

Astaxanthin-Rich Algal Meal and Vitamin C Inhibit *Helicobacter pylori* Infection in BALB/cA Mice

XIN WANG,¹ ROGER WILLÉN,² AND TORKEL WADSTRÖM^{1*}

Department of Infectious Diseases and Medical Microbiology, University of Lund, Lund,¹ and
Department of Pathology, Sahlgrenska University Hospital, Gothenburg,² Sweden

Received 28 December 1999/Returned for modification 10 April 2000/Accepted 19 June 2000

Helicobacter pylori infection in humans is associated with chronic type B gastritis, peptic ulcer disease, and gastric carcinoma. A high intake of carotenoids and vitamin C has been proposed to prevent development of gastric malignancies. The aim of this study was to explore if the microalga *Haematococcus pluvialis* rich in the carotenoid astaxanthin and vitamin C can inhibit experimental *H. pylori* infection in a BALB/cA mouse model. Six-week-old BALB/cA mice were infected with the mouse-passaged *H. pylori* strain 119/95. At 2 weeks post-inoculation mice were treated orally once daily for 10 days (i) with different doses of algal meal rich in astaxanthin (0.4, 2, and 4 g/kg of body weight, with the astaxanthin content at 10, 50, and 100 mg/kg, respectively), (ii) with a control meal (algal meal without astaxanthin, 4 g/kg), or (iii) with vitamin C (400 mg/kg). Five mice from each group were sacrificed 1 day after the cessation of treatment, and the other five animals were sacrificed 10 days after the cessation of treatment. Culture of *H. pylori* and determination of the inflammation score of the gastric mucosae were used to determine the outcome of the treatment. Mice treated with astaxanthin-rich algal meal or vitamin C showed significantly lower colonization levels and lower inflammation scores than those of untreated or control-meal-treated animals at 1 day and 10 days after the cessation of treatment. Lipid peroxidation was significantly decreased in mice treated with the astaxanthin-rich algal meal and vitamin C compared with that of animals not treated or treated with the control meal. Both astaxanthin-rich algal meal and vitamin C showed an inhibitory effect on *H. pylori* growth in vitro. In conclusion, antioxidants may be a new strategy for treating *H. pylori* infection in humans.

The human gastric pathogen *Helicobacter pylori* causes type B chronic gastritis and is associated with peptic ulcer disease as well as gastric cancer (7, 9, 38). Some epidemiological studies have shown the difference between the prevalence of *H. pylori*-associated diseases and intake of certain vitamins and antioxidants in various populations (10, 28, 33) and that a high intake of vitamin C, α -tocopherol, or β -carotene in food reduces the risk of gastric carcinoma (2, 30). *H. pylori* infection in humans is characterized by a marked infiltration of neutrophilic leukocytes of the gastric mucosa, and the generation of reactive oxygen metabolites (ROMs) may play a part in the development of severe chronic type B gastritis (15, 26).

Astaxanthin is a carotenoid found in many different organisms in nature, but the main dietary sources for humans are found in crustaceans and other seafood, especially salmon. Astaxanthin is a powerful lipid-soluble antioxidant in vitro (8, 16, 19) and was shown to be most effective in stimulating immune defenses when different carotenoids were compared (12, 13, 23). Vitamin C is a water-soluble antioxidant required for many biological functions such as the normal synthesis of hormones, neurotransmitters, collagen, and carnitine and the absorption of iron and other substances (17, 27). Vitamin C is a dietary antioxidant which, at a normal physiologic concentration, scavenges ROMs to provide protection against oxidative DNA damage (6, 21). The aim of this study was to explore how the antioxidant astaxanthin from the alga *Haematococcus pluvialis* and vitamin C affect *H. pylori* infection in a BALB/cA mouse model.

MATERIALS AND METHODS

Chemicals. Homogenized and dried cells of the unicellular green alga *Haematococcus pluvialis* rich in astaxanthin (2 to 3% [wt/wt]) and algal meal without astaxanthin as the control meal were obtained from AstaCarotene AB (Gustavsberg, Sweden). Vitamin C (L-ascorbic acid) was purchased from ICN Biomedicals Inc. (Lund, Sweden). Algal meal and control meal were suspended in distilled water and vitamin C was dissolved in distilled water just before use.

Bacterial strains. The *H. pylori* mouse-passaged strain 119/95 was grown on GAB-Camp agar (Gc Agar Base; Becton Dickinson, Lund, Sweden) supplemented with 10% horse serum and incubated for 48 h at 37°C under microaerophilic conditions (35). The cells were harvested in phosphate-buffered saline (PBS), centrifuged at $2,800 \times g$ for 10 min, and resuspended in PBS to a final concentration of 10^9 CFU/ml.

Animals. Six- to eight-week-old conventional BALB/cA mice were used in this study (B&K Universal Company, Stockholm, Sweden). Mice were housed on a 12-h light-12-h dark schedule and fed with rat and mouse standard diet no. 2 (B&K Universal) (34) and water ad libitum.

Experimental design. Sixty mice were inoculated orally through a feeding tube three times at 2-day intervals with 0.1 ml of an *H. pylori* suspension containing 10^9 CFU/ml, and 10 mice were inoculated with PBS as a negative control group. The *H. pylori*-inoculated mice were divided into six groups. Five groups were orally treated with three doses of algal meal rich in astaxanthin (0.4, 2, and 4 g/kg of body weight, in which the astaxanthin content was 10, 50, and 100 mg/kg, respectively), a control algal meal (4 g/kg), or vitamin C (400 mg/kg) once daily for 10 days at 2 weeks postinoculation (p.i.). The infected and normal uninfected control mice were given distilled water through a feeding tube. Half of the animals from each group were sacrificed 1 day after the cessation of treatment, and the other half were sacrificed 10 days after the cessation of treatment.

Mice were killed with carbon dioxide, and their stomachs were collected. The stomachs were opened through the longer curvature using sterile surgical instruments. One-third of the stomachs and duodena, covering all subtypes of mucosa, were used for histopathology. One-third of the stomachs were used for culturing *H. pylori*. The remaining part of the gastric tissue was used for determination of the astaxanthin concentration.

Culture. One-third of stomach biopsies were placed in 0.5 ml of PBS in a 1.5-ml Eppendorf tube and homogenized with a Pellet Pestle Mixer from KEBO Laboratories (Lund, Sweden). The homogenized sample was serially diluted 10-fold. Each 0.1 ml of homogenate was plated on GAB-Camp agar and incubated at 37°C for 5 to 10 days under microaerophilic conditions (36). The *H. pylori* colonies were counted and calculated as \log_{10} CFU per milliliter of homogenate. The presence of *H. pylori* on the culture plates was confirmed by

* Corresponding author. Mailing address: Department of Infectious Diseases and Medical Microbiology, University of Lund, Sölvegatan 23, S-223 62 Lund, Sweden. Phone: 46 46 17 32 40. Fax: 46 46 15 25 64. E-mail: Torkel.Wadstrom@mmb.lu.se.

TABLE 1. Concentrations of total carotenoids and astaxanthin in mouse stomachs

Treatment group (concn of astaxanthin [mg/kg])	Mean concn \pm SD (μ g/kg)			
	1 day after cessation of treatment		10 days after cessation of treatment	
	Total carotenoid	Astaxanthin	Total carotenoid	Astaxanthin
Normal	58 \pm 8	0	51 \pm 3	0
<i>H. pylori</i>	98 \pm 28	0	58 \pm 5	0
<i>H. pylori</i> + algal meal (100)	5,806 \pm 1,162	516 \pm 192	164 \pm 34	49 \pm 10 ^a
<i>H. pylori</i> + algal meal (50)	5,225 \pm 1,344	344 \pm 101	107 \pm 13	26 \pm 3
<i>H. pylori</i> + algal meal (10)	2,926 \pm 668	120 \pm 29 ^b	116 \pm 34	34 \pm 15

^a $P < 0.05$ versus results from the group treated with 50 mg of astaxanthin per kg.

^b $P < 0.05$ versus results from the groups treated with 100 and 50 mg of astaxanthin per kg.

urease, catalase, and oxidase testing, Gram staining, and PCR analysis with *H. pylori* urease primers (20).

Carotenoid and astaxanthin analysis. Stomach samples were homogenized and extracted in acetone (25). The acetone extracts were pooled and mixed vigorously with cyclohexane (1:1) and approximately 200 to 400 μ l of distilled water to obtain phase separation. The samples were then centrifuged, and the concentrations of carotenoids recovered in the hexane phase were determined by measuring the absorbency at 474 nm with a Spectronic 601 spectrophotometer (Milton Roy Co.). An extinction coefficient measured in micrograms per kilogram was used for calculations.

The carotenoid composition was determined by high-pressure liquid chromatography after evaporation of the cyclohexane extract to dryness with nitrogen and dissolving of the carotenoids in chloroform-methanol (2:1). The high-pressure liquid chromatography system (Merck-Hitachi) consisted of a model L6200A Intelligent pump, a model D-2000 injector, and a model L4200 visible light-UV detector set at a wavelength of 474 nm and with 0.1 absorbency unit at full scale. External and internal carotenoid standards (astaxanthin and canthaxanthin, 99% pure; Hoffman-La Roche Ltd., Hvidovre, Denmark) were employed to check the recovery of carotenoid during extraction and the reproducibility of the results of the analytical methods applied. All the solvents and chemicals used were of analytical grade and purchased from Merck, Darmstadt, Germany.

Histopathology. Murine stomach tissues were fixed in 10% buffered formalin and embedded in paraffin, and 4- μ m-thick sections were prepared and stained with hematoxylin and eosin by standard procedures. The degree of inflammation

was scored in a blind manner on a scale of 0 to 3 for body, antrum, and duodenum (36).

Lipid peroxidation assay. Mice stomach tissues were homogenized in 20 mM Tris-HCl, pH 7.4, to a concentration of 10% (wt/vol). Homogenate supernatants (200 μ l) were tested for malondialdehyde (MDA) and 4-hydroxy-2(E)-nonenal with a lipid peroxidation assay kit from Calbiochem (Lund, Sweden). The colorimeters were measured at an absorbency at 586 nm, and tissue lipid peroxidation was calculated as micromoles per gram of tissue.

In vitro inhibition test. MICs were determined as described elsewhere (22) such that each preculture containing 10^3 cells was plated onto GAB-Camp agar with or without various concentrations of algal meal (0.3125 to 20 mg/ml), with algal meal without astaxanthin (5 mg/ml), or with vitamin C (0.5 to 4 mg/ml). The surviving cells were counted on the agar as colonies, and the MIC was defined as the concentration leaving no survivors after 5 to 10 days of incubation under microaerophilic conditions. Ten strains of *H. pylori* were tested, and MICs were shown as a range.

Statistical analysis. The Mann-Whitney U test was used for analysis of colonization and inflammation distribution. The level of significance was chosen to be a P of <0.05 .

RESULTS

Total carotenoid and astaxanthin analysis. The mouse stomachs showed correspondingly high total carotenoid and astaxanthin contents when they were treated with various concentrations of astaxanthin (Table 1). Significant differences were noted between the treated and untreated group, especially for animals just posttreatment. Mice treated with the highest dose of astaxanthin demonstrated a higher astaxanthin content in their stomachs than those of the animals treated with lower doses.

Culture. All noninoculated mice were *H. pylori* negative in culture. Both astaxanthin-rich algal meal (dose from 10 to 100 mg/kg) and vitamin C significantly reduced the number of *H. pylori* organisms in gastric tissue 1 day after the cessation of treatment (3.5 weeks p.i.) compared with the numbers recoverable from the untreated mice and the control mice treated with meal lacking astaxanthin ($P < 0.05$) (Fig. 1). At 10 days after the cessation of treatment (5 weeks p.i.), the numbers of *H. pylori* organisms in the groups treated with astaxanthin-rich algal meal and vitamin C were again significantly lower than the numbers in the groups not treated or treated with the control meal ($P < 0.05$) (Fig. 1). However, the astaxanthin-rich algal meal (100 mg/kg) and vitamin C (400 mg/kg) treatment groups had more numbers of *H. pylori*-negative animals (40%)

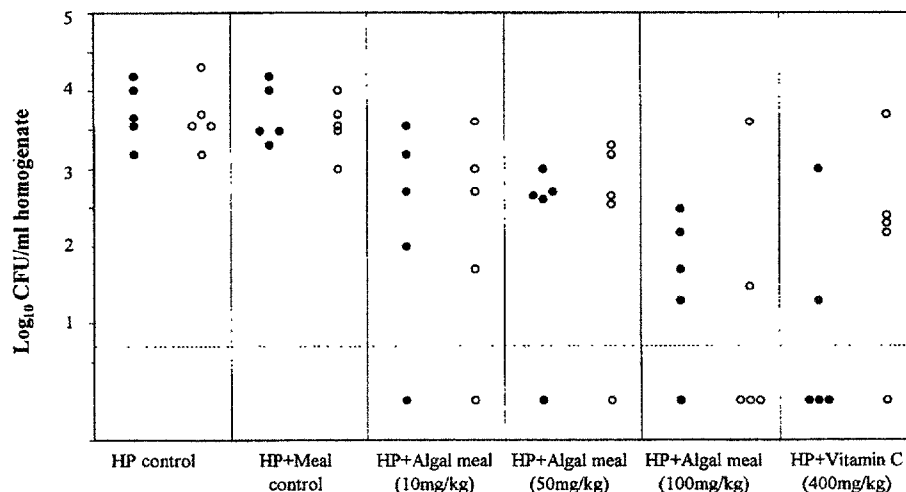

FIG. 1. Effects of different doses of astaxanthin-rich algal meal or vitamin C on the recovery of *H. pylori* from BALB/cA mice. Treatment was started 2 weeks p.i., and samples were taken 3.5 (●) and 5 (○) weeks p.i. Each dot or circle represents the bacterial count from one animal, and the dashed line indicates the limit of detection. HP, *H. pylori*.

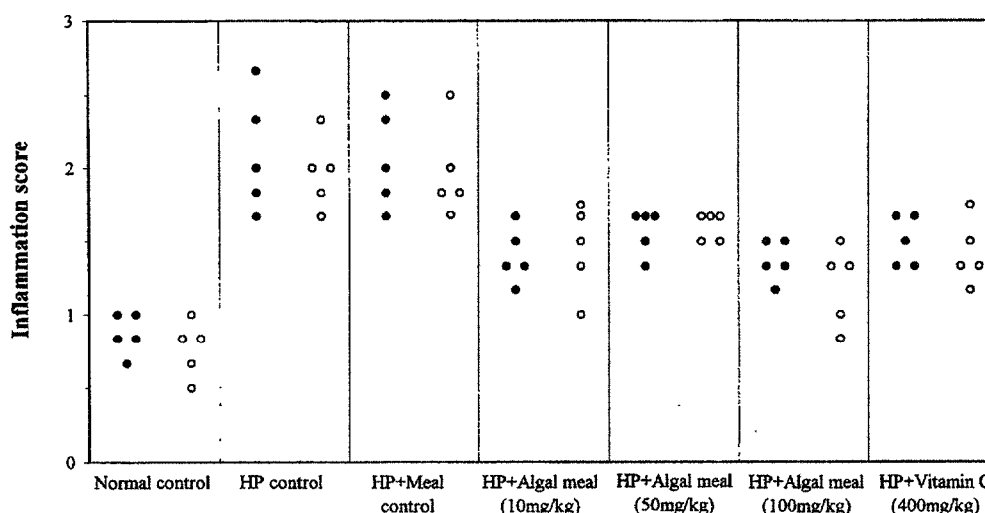

FIG. 2. Inflammation scores for gastritis in BALB/cA mice treated with astaxanthin-rich algal meal and vitamin C at 3.5 (●) and 5 (○) weeks p.i. Each dot or circle represents the inflammation score from one animal. HP, *H. pylori*.

than the astaxanthin-rich algal meal (10 and 50 mg/kg) treatment groups (20%). There were no significant differences among the groups treated with three doses of astaxanthin-rich algal meal and vitamin C.

Histopathology. Mice treated with astaxanthin-rich algal meal or vitamin C showed significantly lower inflammation scores than control mice infected with *H. pylori* or treated with meal lacking astaxanthin 1 day and 10 days after the cessation of treatment ($P < 0.05$) (Fig. 2). The control-meal-treated mice developed gastritis as severe as that of the untreated control animals, and their inflammation scores were significantly higher than those of the non-*H. pylori*-inoculated mice ($P < 0.01$). The mice treated with the highest dose of astaxanthin (100 mg/kg) in algal meal showed significantly lower inflammation scores than the mice treated with 50 mg of astaxanthin per kg ($P < 0.05$).

Normal noninfected control mice showed normal fundic mucosae (Fig. 3A). Mice treated with astaxanthin-rich algal meal (100 mg/kg) or vitamin C (400 mg/kg) showed fewer inflammatory cells in their mucosae than infected control mice (Fig. 3B to D).

Lipid peroxidation. The concentrations of MDA and 4-hydroxyalkenals in murine stomachs (in micromoles per gram of tissue) were significantly increased in *H. pylori*-infected untreated and control-meal (algal meal without astaxanthin)-treated mice compared with concentrations in normal control animals ($P < 0.01$). All astaxanthin-rich algal meal- or vitamin C-treated mice showed significant decreases in lipid peroxidation compared with levels in the untreated and control-meal-treated animals ($P < 0.05$) (Fig. 4).

In vitro inhibition. Astaxanthin-rich algal meal inhibited *H. pylori* growth at 0.3125 to 2.5 mg/ml (astaxanthin content, 6.25 to 50 μ g/ml, pH 7.2), while algal meal without astaxanthin did not show this effect at 5 mg/ml. Vitamin C inhibited the growth of *H. pylori* at concentrations of 0.5 to 2 mg/ml (pH 7.2).

DISCUSSION

We have shown that antioxidants such as algal meal rich in astaxanthin as well as vitamin C inhibit *H. pylori* infection in BALB/cA mice. Among the three doses of astaxanthin tested,

the highest dose (100 mg/kg) showed the best effect in reducing bacterial load and gastric inflammation. This finding is to our knowledge the first demonstration of an antimicrobial activity of astaxanthin-rich algal meal against *H. pylori* and associated gastric inflammation.

H. pylori infection has been associated with a decreased level of vitamin C and of major antioxidants (e.g., β -carotene) in human gastric tissue (5, 26). We found that vitamin C reduced bacterial colonization in the murine stomach and decreased the inflammation score. Interestingly, Jarosz et al. (11) reported that a high daily dose of vitamin C for 4 weeks (5 g per day) given to *H. pylori*-infected patients with chronic gastritis resulted in apparent *H. pylori* eradication in 30% of treated patients. In those patients the highly significant rise in total vitamin C concentration in the gastric juice persisted for at least 4 weeks posttreatment. Vitamin C not only seems to be an antioxidant and a free radical scavenger (17, 21, 26) but also shows antimicrobial activity against *H. pylori* both in vitro and in a Mongolian gerbil infection model (39).

Epidemiological evidence and clinical experiments suggest that vitamin C may exert a protective effect against the development of *H. pylori*-associated gastric carcinoma (4, 6, 37), but the mechanisms involved are not so clear.

The carotenoid astaxanthin has been established to be a powerful antioxidant in vitro (15, 24) and was previously shown to be able to prevent oral carcinogenesis in an experimental rat model (32). However, this carotenoid has not previously been shown to have an antimicrobial activity. We found that algal meal rich in astaxanthin has an inhibitory effect on *H. pylori* growth in vitro and also colonization in mouse stomach. BALB/cA mice treated with astaxanthin-rich algal meal showed decreased lipid peroxidation and granulocyte infiltration in their gastric mucosae.

H. pylori-infected individuals show high oxidative stress and high levels of ROMs in their gastric mucosae and an increased gastric antioxidative capacity after the eradication of *H. pylori* (14). A recent study of the formation of pro- and antioxidants to *H. pylori* infection in a Mongolian gerbil model showed an increase in the level of lipid peroxidation and activated glutathione turnover (31).

Astaxanthin acts as an antioxidant that protects against tis-

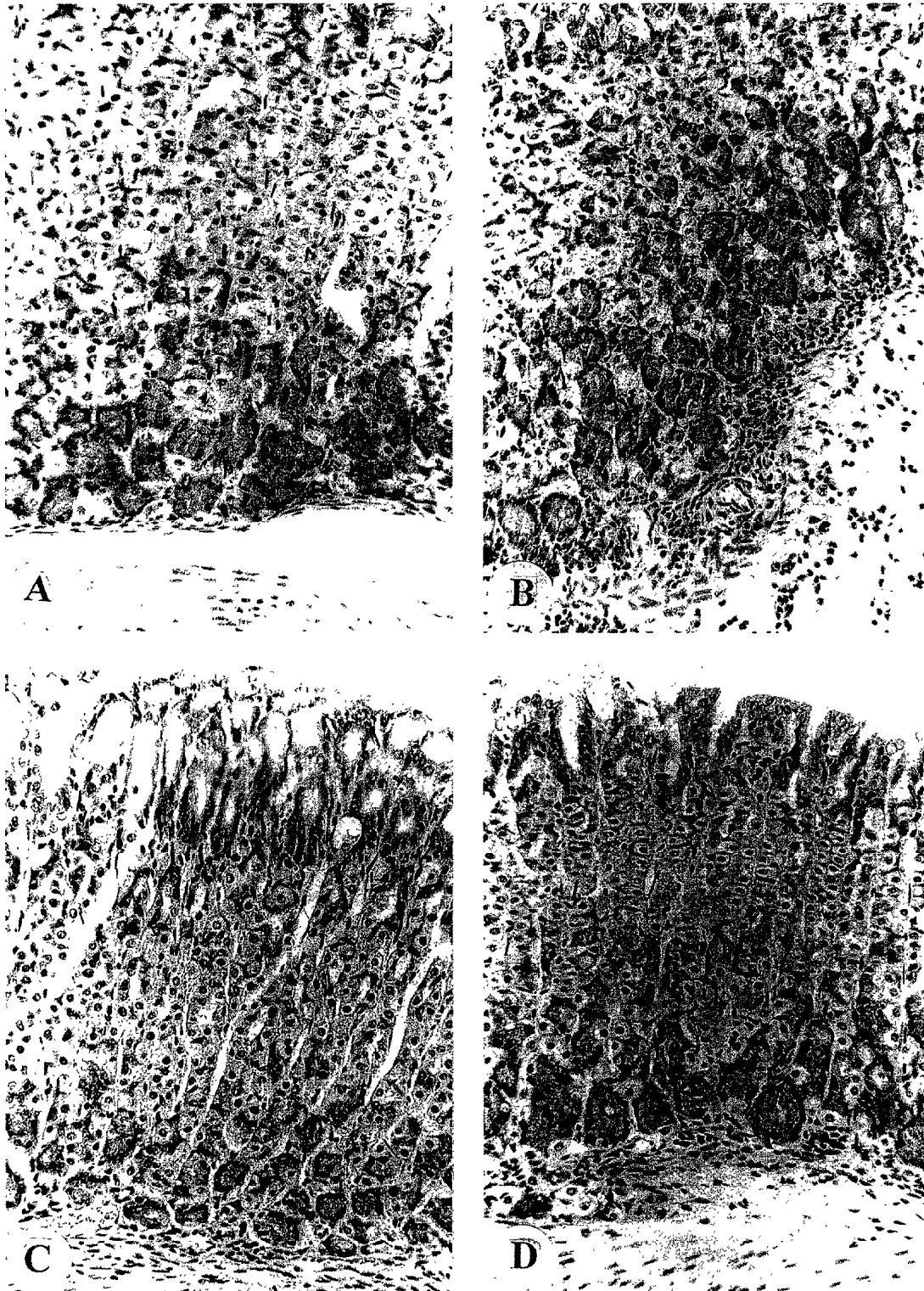

FIG. 3. (A) Normal fundic mucosa from an uninfected control mouse; (B) tissue from an *H. pylori*-infected mouse with a large amount of acute inflammatory cell infiltration within the mucosa and along the lamina muscular mucosa; (C and D) less inflammation (small amount of inflammatory cell infiltration) in mice treated with astaxanthin-rich algal meal and vitamin C, respectively.

- of carotenoids in *in vitro* cell culture experiments. *Int. J. Immunopharmacol.* 18:753-758.
24. Palozza, P., and N. I. Krinsky. 1992. Astaxanthin and canthaxanthin are potent antioxidants in a membrane model. *Arch. Biochem. Biophys.* 297: 291-295.
 25. Pettersson, A., and Å. Lignell. 1999. Astaxanthin deficiency in eggs and fry of Baltic salmon (*Salmo salar*) with the M74 syndrome. *Ambio* 28:43-46.
 26. Phull, P. S., C. J. Green, and M. R. Jacyna. 1995. A radical view of the stomach: the role of oxygen-derived free radicals and antioxidants in gastroduodenal disease. *Eur. J. Gastroenterol. Hepatol.* 7:265-274.
 27. Rebouche, C. J. 1991. Ascorbic acid and carnitine biosynthesis. *Am. J. Clin. Nutr.* 54(Suppl. 6):1147S-1152S.
 28. Shinchi, K., H. Ishii, K. Imanishi, and S. Kono. 1997. Relationship of cigarette smoking, alcohol use and dietary habits with *Helicobacter pylori* infection in Japanese men. *Scand. J. Gastroenterol.* 32:651-655.
 29. Sommer, F., G. Faller, P. Konturek, T. Kirchner, E. G. Hahn, J. Zeus, M. Rollinghoff, and M. Lohoff. 1998. Antrum- and corpus mucosa-infiltrating CD4⁺ lymphocytes in *Helicobacter pylori* gastritis display a Th1 phenotype. *Infect. Immun.* 66:5543-5546.
 30. Stahelin, H. B., K. F. Gey, M. Eichholzer, and E. Luden. 1991. Beta-carotene and cancer prevention. *Am. J. Clin. Nutr.* 53:265S-269S.
 31. Suzuki, H., M. Mori, K. Seto, A. Kai, C. Kawaguchi, M. Suzuki, M. Sue-matsu, T. Yoneta, S. Miura, and H. Ishii. 1999. *Helicobacter pylori*-associated gastric pro- and antioxidant formation in Mongolian gerbils. *Free Radic. Biol. Med.* 26:679-684.
 32. Tanaka, T., H. Makita, M. Ohnishi, H. Mori, K. Satoh, and A. Hara. 1995. Chemoprevention of rat oral carcinogenesis by naturally occurring xanthophylls, astaxanthin and canthaxanthin. *Cancer Res.* 55:4059-4064.
 33. Tsugane, S., Y. Tei, T. Takahashi, S. Watanabe, and K. Sugano. 1994. Salty food intake and risk of *Helicobacter pylori* infection. *Jpn. J. Cancer Res.* 85:474-478.
 34. Wang, X., H. Sjunnesson, E. Sturegård, T. Wadström, R. Willén, and P. Aleljung. 1998. Dietary factors influence the recovery rates of *Helicobacter pylori* in a BALB/cA mouse model. *Zentbl. Bakteri.* 288:195-205.
 35. Wang, X., E. Sturegård, R. Rupa, H. O. Nilsson, P. A. Aleljung, B. Carlen, R. Willén, and T. Wadström. 1997. Infection of BALB/cA mice by spiral and coccoid forms of *Helicobacter pylori*. *J. Med. Microbiol.* 46:657-663.
 36. Wang, X., R. Willén, T. Wadström, and P. Aleljung. 1998. RAPD-PCR, histopathological and serological analysis of four mouse strains infected with multiple strains of *Helicobacter pylori*. *Microb. Ecol. Health Dis.* 10:148-154.
 37. Waring, A. J., I. M. Drake, C. J. Schorah, K. L. White, D. A. Lynch, A. T. Axon, and M. F. Dixon. 1996. Ascorbic acid and total vitamin C concentrations in plasma, gastric juice, and gastrointestinal mucosa: effects of gastritis and oral supplementation. *Gut* 38:171-176.
 38. Warren, J. R., and B. Marshall. 1983. Unidentified curved bacilli on gastric epithelium in active chronic gastritis. *Lancet* i:1273-1275.
 39. Zhang, H. M., N. Wakisaka, O. Maeda, and T. Yamamoto. 1997. Vitamin C inhibits the growth of a bacterial risk factor for gastric carcinoma: *Helicobacter pylori*. *Cancer* 80:1897-1903.