

## New Diagnoses of Connective Tissue, Rheumatoid, and Autoimmune Disease

Pt. ID	Patient Information	Diagnosis	Time to Onset of Diagnosis	Rupture status	Summary	Adverse Events
	<b>Cohort:</b> Augmentation <b>DOS:</b> <b>Implant Type:</b> textured round gel <b>Placement:</b> subglandular <b>MRI Substudy:</b> YES <b>MRI Scan Dates:</b> <b>Investigator:</b>	Hashimoto's Thyroiditis	17 months (date reported : April 2002)	No rupture	Hashimoto's thyroiditis diagnosed at 2 year visit. Documented with rheumatology consult.	new diagnosis of rheumatic disease R- unilateral low nipple sensit
	<b>Cohort:</b> Augmentation <b>DOS:</b> <b>Implant Type:</b> smooth round gel <b>Placement:</b> subglandular <b>MRI Substudy:</b> NO <b>MRI Scan Dates:</b> <b>Investigator:</b>	Rheumatoid arthritis	19 months (date reported: May 2003)	No rupture	At her two year visit, this patient reported multiple symptoms and she was referred to a rheumatologist. Doctor's notes state the patient says she probably had symptoms prior to surgery, although she did not report any at her baseline visit. Reported seronegative rheumatoid arthritis at 2 year visit.	New diagnosis of rheumatic disease 5/2003 Bilateral Baker III capsular contr.
	<b>Cohort:</b> Augmentation <b>Implant Type:</b> smooth round gel <b>Placement:</b> subpectoral <b>MRI Substudy:</b> NO <b>MRI Scan Dates:</b> n/a <b>Investigator:</b>	Hypothyroidism	32 months (date reported: June 2002)	Not scanned	At the two year visit, this patient reported multiple symptoms and she was referred to a rheumatologist. Rheumatoid arthritis reported at 2 year visit. Arthritis not mentioned in 2-year rheumatology consult. Consult was reviewed by a rheumatology expert who indicated patient had hypothyroidism and as a result has thyroiditis, which is autoimmune in origin.	New diagnosis of rheumatic disease
	<b>Cohort:</b> Revision <b>DOS:</b> <b>Implant Type:</b> textured round gel <b>Placement:</b> submuscular <b>MRI Substudy:</b> YES <b>MRI Scan Dates:</b> <b>Investigator:</b>	Fibromyalgia	12 months (date reported: 2002)	No rupture	At her two year visit, this patient reported multiple symptoms and she was referred to a rheumatologist who confirmed diagnosis of fibromyalgia	New diagnosis of rheumatic disease

Pt. ID	Patient Information	Diagnosis	Time to Onset of Diagnosis	Rupture Status	Summary	Adverse Events
	<b>Cohort:</b> Revision <b>DOS:</b> <b>Impla</b> . . . mooth round gel <b>Placement:</b> submuscular <b>MRI Substudy:</b> NO <b>MRI Scan Dates:</b> n/a <b>Investigator</b>	Pyoderma gangrenosum	12 months (date reported: June 2002)	No scan	Pyoderma gangrenosum diagnosed at 1 year. Dermatologist treating her with steroids for pyoderma gangrenosum. A rheumatology expert reviewed the documents and said this patient could have an autoimmune disease, and it is usually associated with IBS or Crohn's disease. To be conservative, it is being reported as a new diagnosis of rheumatic disease.	New diagnosis of rheumatic disease 2/2002 Left breast pain not associated with other complication 8/9/01 Infection 7/30/01
	<b>Cohort:</b> Reconstruction <b>DOS:</b> 11/13/01 <b>Implant Type:</b> textured round gel <b>Placement:</b> submuscular <b>MRI Substudy:</b> YES <b>MRI Scan Dates:</b> 7/25/02, 8/26/03 <b>Investigator:</b> . . . ile	Fibromyalgia	9 months (date reported: July 2002)	No rupture	At the 1 year visit, patient reported multiple symptoms and was referred to a rheumatologist who confirmed diagnosis of fibromyalgia.	Asymmetry on Right side 1/28/02

**MENTOR****Core Gel Breast  
IDE Clinical Trial****2 YEAR VISIT****PATIENT STUDY ID:**

TRIAL NO.

COUNTRY NO

SITE NO

PATIENT NO

PATIENT INITIALS

0 0 1

first middle last

**INVESTIGATOR-COMPLETED RHEUMATIC DISEASE DIAGNOSIS QUESTIONNAIRE**

Has the patient been diagnosed by a RHEUMATOLOGIST for any of the following since the last visit?

**If YES, complete Adverse Event Report.**

RHEUMATIC DISEASE		NO YES		DATE OF ONSE (if known)	
				month	year
<b>Connective Tissue Disorders:</b>	SLE	<input type="checkbox"/>	<input type="checkbox"/>		
	Sjogren's Syndrome	<input type="checkbox"/>	<input type="checkbox"/>		
	Scleroderma	<input type="checkbox"/>	<input type="checkbox"/>		
	Polymyositis	<input type="checkbox"/>	<input type="checkbox"/>		
	Other Connective Tissue Disorders	<input type="checkbox"/>	<input type="checkbox"/>		
<b>Inflammatory Arthritis:</b>	Rheumatoid Arthritis	<input type="checkbox"/>	<input type="checkbox"/>		
	Crystalline Arthritis	<input type="checkbox"/>	<input type="checkbox"/>		
	Infectious Arthritis	<input type="checkbox"/>	<input type="checkbox"/>		
	Spondyarthropathies	<input type="checkbox"/>	<input type="checkbox"/>		
	Other Inflammatory Arthritis	<input type="checkbox"/>	<input type="checkbox"/>		
<b>Non-Inflammatory Rheumatic Conditions:</b>	Osteoarthritis	<input type="checkbox"/>	<input type="checkbox"/>		
	Fibromyalgia	<input type="checkbox"/>	<input type="checkbox"/>		
	Chronic Fatigue	<input type="checkbox"/>	<input type="checkbox"/>		
	Other Mechanical or Degenerative	<input type="checkbox"/>	<input type="checkbox"/>		
	Other, specify: _____	<input type="checkbox"/>	<input type="checkbox"/>		
Other, specify: _____	<input type="checkbox"/>	<input type="checkbox"/>			

*Disease must be diagnosed by a rheumatologist.*

Rheumatologist who made diagnosis

Name: \_\_\_\_\_

Address: \_\_\_\_\_

Phone: \_\_\_\_\_

ARTHRITIS AND COLLAGEN VASCULAR DISEASES

December 10, 2002

[REDACTED]

[REDACTED] whom you so kindly referred, was seen for rheumatologic evaluation on December 10, and the following is a summary of my findings and recommendations.

This 33-year-old woman gave a history of having bilateral breast implants in November of 2000. She has done very well with these and is satisfied with the results. However, in May of 2002, she developed evidence of Hashimoto's thyroiditis, with an elevated TSH level and an elevated thyroid antibody level as well. On direct questioning, she has no clinical symptoms to suggest other autoimmune diseases except for mild muscle aching which she has had over the last two months.

The additional medical history reveals that she has had elevated lipid values. In February of 1999 she had anterior cruciate ligament repair in the left knee following a ski accident, and in September of 2001 she again had surgery on the left knee for a meniscal tear from a soccer injury.

She is allergic to sulfa.

There is no family history of any significant arthritis.

The physical examination showed a 33-year-old woman with a blood pressure of 110/80, pulse 60, temperature 98. She was five feet, three inches in height and 124 pounds in weight. The general physical examination showed the bilateral breast implants. The musculoskeletal examination showed evidence of prior surgery involving the left knee, but no evidence of synovitis involving any joints of the upper or the lower extremities. She had some tightening of the paracervical and trapezius musculature felt to be related to stress.

Laboratory studies done in Santa Cruz on May 23, 2002 showed an elevated value for thyroid peroxidase and a normal value for thyroglobulin AB. TSH

RE: [REDACTED]

was also elevated at that time at 54.37. On November 20, 2002, an ANA was 0.3. HIV antibody was negative. A CBC was normal and the sedimentation rate was 12.

Cholesterol levels in May of 2002 showed a total cholesterol of 243, triglycerides 114, HDL cholesterol 55, and LDL cholesterol 165.

No x-rays were taken here.

It is my impression that [REDACTED] has the following:

1. A history of bilateral breast implants in November of 2000 with good results.
2. History of the development of Hashimoto's thyroiditis in May of 2002, with seemingly adequate control on Synthroid 1 milligram daily.
3. Hyperlipidemia. These studies will need to be repeated once her thyroid is adequately regulated.
4. Despite the development of Hashimoto's thyroiditis, I could not find evidence of any other autoimmune disease.
5. History of two surgical procedures on the left knee, including an anterior cruciate ligament repair and a meniscal tear repair.
6. History of sulfa allergy. The patient should therefore not take Celebrex in the future.

In order to assess her status further, I did an immunologic profile and asked her to call me in two weeks so that I can give her those results. Copies of those laboratory studies will be forwarded to your office.

Many thanks for allowing us to share in her care. I did not give her another appointment to return here, but would be happy to see her again any time you may feel it indicated.

Best regards,



J.P.

ST



cc



1

OR

901726

1

MRI BREAST BILATERAL

HISTORY: MENTOR CORE GEL BREAST STUDY

TECHNIQUE: Examination performed on the Siemens 1.5 T Vision unit.  
Sagittal and axial T2 weighted sequences were obtained.

FINDINGS: The patient has bilateral breasts implants. The implants are not fully distended and have multiple folds and radial folds. There is no extraluminal fluid or abnormal signal seen. There is no fluid collection or cyst. No other masses or lesions are identified.

The implants are not subpectoral.

IMPRESSION: Bilateral breast implants but no evidence of leakage or rupture.

RECEIVED

RADIOLOGIC CONSULTATION

**MENTOR****MRI Silicone Breast Implant Evaluation Data Sheet**

PATIENT STUDY ID:	TRIAL NO 10-009	COUNTRY NO 0 | 0 | 1	PATIENT NO [REDACTED]
-------------------	--------------------	-------------------------	--------------------------

**MRI EVALUATION**

Patient's Date of Birth: [REDACTED]

MRI Reviewer: \_\_\_\_\_

Scan Quality (check one):

Date of MRI Evaluation:

1	1	1	2	2	4	0	4
month		day		year			

- 1 ☒ Good  
 2 ☐ Adequate  
 3 ☐ Inadequate

	<b>RIGHT</b>	<b>LEFT</b>
	<input type="checkbox"/> Not Implanted with Study Device	<input type="checkbox"/> Not Implanted with Study Device
Device Placement:	1 <input type="checkbox"/> Submuscular 2 <input checked="" type="checkbox"/> Subglandular	1 <input type="checkbox"/> Submuscular 2 <input checked="" type="checkbox"/> Subglandular
Implant Type:	1 <input type="checkbox"/> Smooth 2 <input checked="" type="checkbox"/> Siltex	1 <input type="checkbox"/> Smooth 2 <input checked="" type="checkbox"/> Siltex
Implant Evaluation:	1 <input checked="" type="checkbox"/> No Evidence of Rupture 2 <input type="checkbox"/> Indeterminate Evidence of Rupture 3 <input type="checkbox"/> Rupture: Check one Type: 1 <input type="checkbox"/> Intracapsular 2 <input type="checkbox"/> Extracapsular Check one Condition: 1 <input type="checkbox"/> Uncollapsed 2 <input type="checkbox"/> Partially Collapsed 3 <input type="checkbox"/> Fully Collapsed (linguini sign)	1 <input checked="" type="checkbox"/> No Evidence of Rupture 2 <input type="checkbox"/> Indeterminate Evidence of Rupture 3 <input type="checkbox"/> Rupture: Check one Type: 1 <input type="checkbox"/> Intracapsular 2 <input type="checkbox"/> Extracapsular Check one Condition: 1 <input type="checkbox"/> Uncollapsed 2 <input type="checkbox"/> Partially Collapsed 3 <input type="checkbox"/> Fully Collapsed (linguini sign)
Soft Tissue Evaluation:	1 <input checked="" type="checkbox"/> No Evidence of Extracapsular Silicone 2 <input type="checkbox"/> Indeterminate for Extracapsular Silicone 3 <input type="checkbox"/> Definite Extracapsular Silicone	1 <input checked="" type="checkbox"/> No Evidence of Extracapsular Silicone 2 <input type="checkbox"/> Indeterminate for Extracapsular Silicone 3 <input type="checkbox"/> Definite Extracapsular Silicone

Notes: \_\_\_\_\_

 \_\_\_\_\_  
 \_\_\_\_\_

Revised: \_\_\_\_\_

10	18	2023
month	day	year

*This study was not designed to detect breast cancer, and so the findings and impressions here should not replace routine screening mammography and clinical examination. Some implant ruptures and small amounts of soft tissue silicone below our thresholds for detection may not be seen by this method.*





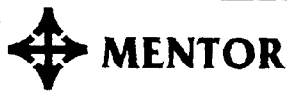

# MRI Silicone Breast Implant Evaluation Data Sheet

PATIENT STUDY ID:	TRIAL NO 10-009	COUNTRY NO 0 | 0 | 1	PATIENT INITIALS	PATIENT SOCIAL SECURITY NO.
-------------------	--------------------	-------------------------	------------------	-----------------------------

## MRI EVALUATION

Patient's Date of Birth:

month day year

MRI Reviewer: \_\_\_\_\_

Date of MRI Evaluation:

01 | 11 | 2012  
month day year

Scan Quality (check one):

- 1 ☐ Good  
2 ☒ Adequate  
3 ☐ Inadequate

### RIGHT

☐ Not Implanted with Study Device

### LEFT

☐ Not Implanted with Study Device

Device Placement:

- 1 ☐ Submuscular  
2 ☒ Subglandular

- 1 ☐ Submuscular  
2 ☒ Subglandular

Implant Evaluation:

- 1 ☒ No Evidence of Rupture  
2 ☐ Indeterminate Evidence of Rupture  
3 ☐ Rupture:

Check one Type:

- 1 ☐ Intracapsular  
2 ☐ Extracapsular

Check one Condition:

- 1 ☐ Uncollapsed  
2 ☐ Partially Collapsed  
3 ☐ Fully Collapsed (linguini sign)

- 1 ☒ No Evidence of Rupture  
2 ☐ Indeterminate Evidence of Rupture  
3 ☐ Rupture:

Check one Type:

- 1 ☐ Intracapsular  
2 ☐ Extracapsular

Check one Condition:

- 1 ☐ Uncollapsed  
2 ☐ Partially Collapsed  
3 ☐ Fully Collapsed (linguini sign)

Soft Tissue Evaluation:

- 1 ☒ No Evidence of Extracapsular Silicone  
2 ☐ Indeterminate for Extracapsular Silicone  
3 ☐ Definite Extracapsular Silicone

- 1 ☒ No Evidence of Extracapsular Silicone  
2 ☐ Indeterminate for Extracapsular Silicone  
3 ☐ Definite Extracapsular Silicone

Notes:

Should double images say

Reviewer's Signature: \_\_\_\_\_

03 | 21 | 2012  
month day year

This study was not designed to detect breast cancer, and so the findings and impressions here should not replace routine screening mammography and clinical examination. Some implant ruptures and small amounts of soft tissue silicone below our thresholds for detection may not be seen by this method

**MENTOR****Core Gel Breast  
IDE Clinical Trial****2 YEAR VISIT****PATIENT STUDY ID:**

TRIAL NO

10-009

COUNTRY NO

0 0 1

SITE NO


PATIENT NO

PATIENT INITIALS

**RHEUMATOLOGY SYMPTOMS (Page 1 of 2)**1 ☐ No symptomPlease check any **current** symptoms which:

1. The patient experiences on a regular basis
2. The cause is unknown and cannot be attributed to any patient activity.

RHEUMATOLOGY SYMPTOM	STATUS SINCE LAST VISIT		DATE OF ONSET (only if new since last visit)		STATUS AS OF THIS VISIT	
	CONTINUING	NEW	month	year	RESOLVED	CONTINUING
Loss of weight without dieting	<input type="checkbox"/>	<input type="checkbox"/>			<input type="checkbox"/>	<input type="checkbox"/>
Fatigue	<input type="checkbox"/>	<input checked="" type="checkbox"/>	11	02	<input type="checkbox"/>	<input type="checkbox"/>
Insomnia	<input type="checkbox"/>	<input checked="" type="checkbox"/>	11	02	<input type="checkbox"/>	<input type="checkbox"/>
Weakness	<input type="checkbox"/>	<input type="checkbox"/>			<input type="checkbox"/>	<input type="checkbox"/>
Exhaustion	<input type="checkbox"/>	<input type="checkbox"/>			<input type="checkbox"/>	<input type="checkbox"/>
Joint swelling	<input type="checkbox"/>	<input type="checkbox"/>			<input type="checkbox"/>	<input type="checkbox"/>
Heel pain	<input type="checkbox"/>	<input type="checkbox"/>			<input type="checkbox"/>	<input type="checkbox"/>
Frequent muscle cramps	<input type="checkbox"/>	<input type="checkbox"/>			<input type="checkbox"/>	<input type="checkbox"/>
Numbness of feet	<input type="checkbox"/>	<input type="checkbox"/>			<input type="checkbox"/>	<input type="checkbox"/>
Ringings in ears	<input type="checkbox"/>	<input type="checkbox"/>			<input type="checkbox"/>	<input type="checkbox"/>
Pain/grittiness in eyes	<input type="checkbox"/>	<input type="checkbox"/>			<input type="checkbox"/>	<input type="checkbox"/>
Dryness of eyes, nose	<input type="checkbox"/>	<input type="checkbox"/>			<input type="checkbox"/>	<input type="checkbox"/>
Pain on swallowing or chewing	<input type="checkbox"/>	<input type="checkbox"/>			<input type="checkbox"/>	<input type="checkbox"/>
Neck pain/stiffness	<input type="checkbox"/>	<input type="checkbox"/>			<input type="checkbox"/>	<input type="checkbox"/>
Pain on breathing	<input type="checkbox"/>	<input type="checkbox"/>			<input type="checkbox"/>	<input type="checkbox"/>
Heart murmurs	<input type="checkbox"/>	<input type="checkbox"/>			<input type="checkbox"/>	<input type="checkbox"/>
Loss of appetite	<input type="checkbox"/>	<input type="checkbox"/>			<input type="checkbox"/>	<input type="checkbox"/>
Persistent fever	<input type="checkbox"/>	<input type="checkbox"/>			<input type="checkbox"/>	<input type="checkbox"/>
Night sweats	<input type="checkbox"/>	<input type="checkbox"/>			<input type="checkbox"/>	<input type="checkbox"/>
Generalized aching	<input type="checkbox"/>	<input type="checkbox"/>			<input type="checkbox"/>	<input type="checkbox"/>
Loss of height	<input type="checkbox"/>	<input type="checkbox"/>			<input type="checkbox"/>	<input type="checkbox"/>
Joint pain	<input type="checkbox"/>	<input type="checkbox"/>			<input type="checkbox"/>	<input type="checkbox"/>
Frequent muscle pain	<input type="checkbox"/>	<input type="checkbox"/>			<input type="checkbox"/>	<input type="checkbox"/>

 <b>MENTOR</b>	<b>Core Gel Breast IDE Clinical Trial</b>			<b>2 YEAR VISIT</b>		
	<b>PATIENT STUDY ID:</b>	<b>TRIAL NO</b> 10-009	<b>COUNTRY NO</b> 0 | 0 | 1	<b>SITE NO</b>	<b>PATIENT NO</b> 0	<b>PATIENT INITIALS</b> first middle last

**RHEUMATOLOGY SYMPTOMS (Page 2 of 2)**

 Please check any **current** symptoms which:

1. The patient experiences on a regular basis
2. The cause is unknown and cannot be attributed to any patient activity.

RHEUMATOLOGY SYMPTOM	STATUS SINCE LAST VISIT		DATE OF ONSET (only if new since last visit)		STATUS AS OF THIS VISIT	
	CONTINUING	NEW	month	year	RESOLVED	CONTINUING
Numbness of hands	<input type="checkbox"/>	<input type="checkbox"/>			<input type="checkbox"/>	<input type="checkbox"/>
Jaw pain	<input type="checkbox"/>	<input type="checkbox"/>			<input type="checkbox"/>	<input type="checkbox"/>
Open sores	<input type="checkbox"/>	<input type="checkbox"/>			<input type="checkbox"/>	<input type="checkbox"/>
Redness of eyes	<input type="checkbox"/>	<input type="checkbox"/>			<input type="checkbox"/>	<input type="checkbox"/>
Dryness of mouth	<input type="checkbox"/>	<input type="checkbox"/>			<input type="checkbox"/>	<input type="checkbox"/>
Back pain/stiffness	<input type="checkbox"/>	<input checked="" type="checkbox"/>	10	02	<input type="checkbox"/>	<input type="checkbox"/>
Severe chest pains	<input type="checkbox"/>	<input type="checkbox"/>			<input type="checkbox"/>	<input type="checkbox"/>
Chronic cough	<input type="checkbox"/>	<input type="checkbox"/>			<input type="checkbox"/>	<input type="checkbox"/>
Difficulty swallowing	<input type="checkbox"/>	<input type="checkbox"/>			<input type="checkbox"/>	<input type="checkbox"/>
Frequent, severe or persistent diarrhea or constipation	<input type="checkbox"/>	<input type="checkbox"/>			<input type="checkbox"/>	<input type="checkbox"/>
Severe rashes	<input type="checkbox"/>	<input type="checkbox"/>			<input type="checkbox"/>	<input type="checkbox"/>
Frequent muscle cramps	<input type="checkbox"/>	<input type="checkbox"/>			<input type="checkbox"/>	<input type="checkbox"/>
Severe dryness of skin	<input type="checkbox"/>	<input type="checkbox"/>			<input type="checkbox"/>	<input type="checkbox"/>
Tender lumps/bumps	<input type="checkbox"/>	<input type="checkbox"/>			<input type="checkbox"/>	<input type="checkbox"/>
Excessive sensitivity to sun	<input type="checkbox"/>	<input type="checkbox"/>			<input type="checkbox"/>	<input type="checkbox"/>
Color changes on hands or feet with cold exposure	<input type="checkbox"/>	<input type="checkbox"/>			<input type="checkbox"/>	<input type="checkbox"/>
Joint pain	<input type="checkbox"/>	<input type="checkbox"/>			<input type="checkbox"/>	<input type="checkbox"/>
Frequent hives	<input type="checkbox"/>	<input type="checkbox"/>			<input type="checkbox"/>	<input type="checkbox"/>
Numbness of hands	<input type="checkbox"/>	<input type="checkbox"/>			<input type="checkbox"/>	<input type="checkbox"/>
Tightness of skin	<input type="checkbox"/>	<input type="checkbox"/>			<input type="checkbox"/>	<input type="checkbox"/>
Unusual hair loss	<input type="checkbox"/>	<input type="checkbox"/>			<input type="checkbox"/>	<input type="checkbox"/>
Tenderness of scalp	<input type="checkbox"/>	<input type="checkbox"/>			<input type="checkbox"/>	<input type="checkbox"/>
Severe bruising with little or no injury	<input type="checkbox"/>	<input type="checkbox"/>			<input type="checkbox"/>	<input type="checkbox"/>

4990

PROTOCOL : NA 15768H  
PATIENT NUMBER :  
PATIENT INITIALS :  
DATE SENT : 2/28/2004


If a more detailed explanation is needed, please attach \_\_\_\_\_  
 I have reviewed the above and supplied data as indicated. I have obtained a copy for the patient's CRF file, and I authorize the CRF to be shared with \_\_\_\_\_

DATE : 3-1-98

DATE : 3/2/67

CRA's SIGNATURE :

Copy w/ corrections

 <b>MENTOR</b>	<b>Core Gel Breast IDE Clinical Trial</b>		<b>ADVERSE EVENTS</b>				<b>2 YEAR VISIT</b>	
	<b>PATIENT STUDY ID:</b> TRIAL NO. 10-009	COUNTRY NO 0 0 1	SITE NO	PATIENT NO	PATIENT INITIALS (last middle first)	<input type="checkbox"/> No Adverse Events		

Enter one adverse event per line. If the event was experienced at more than one body site, enter each body site on a separate line.

AE CODE* (See Below)	CAUSALITY 1 = Procedure related 2 = Device related 3 = Unknown 4 = Other	EVENT SIDE 0 = N/A 1 = Right 2 = Left	ASSOCIATED BREAST PAIN 0 = None 1 = Mild 2 = Moderate 3 = Severe	ONSET DATE month day year	SEVERITY 1 = Mild 2 = Moderate 3 = Severe	TREATMENT REQUIRED (check all that apply) 1 = No Treatment 2 = Medication (specify) 3 = Secondary Procedure (enter Procedure Type Code and date below, and complete Secondary Procedures Report for all procedures performed for this date)** 4 = Hospitalization (specify # of days and admission date) 5 = Other (specify)	OUTCOME 1 = Resolved 2 = Ongoing 3 = Death 4 = Unknown	RESOLUTION DATE month day year
18	<input type="checkbox"/> 1 <input checked="" type="checkbox"/> 3	<input checked="" type="checkbox"/> 0	<input checked="" type="checkbox"/> 0 <input type="checkbox"/> 3	04 11 2002	<input checked="" type="checkbox"/> 4	<input type="checkbox"/> 1 <input checked="" type="checkbox"/> 2 <u>Levothyroxine/Phenothiazine</u> <input type="checkbox"/> 3 Procedure Type Code: _____ Procedure Date: ____/____/____ <input type="checkbox"/> 4 ____ days, Date: ____/____/____ <input type="checkbox"/> 5 _____	<input type="checkbox"/> 1 <input type="checkbox"/> 4	
	<input type="checkbox"/> 1 <input type="checkbox"/> 3	<input type="checkbox"/> 0	<input type="checkbox"/> 0 <input type="checkbox"/> 3			<input type="checkbox"/> 1 <input type="checkbox"/> 2 <input type="checkbox"/> 3 Procedure Type Code: _____ Procedure Date: ____/____/____ <input type="checkbox"/> 4 ____ days, Date: ____/____/____ <input type="checkbox"/> 5 _____	<input type="checkbox"/> 1 <input type="checkbox"/> 4	

Investigator's Signature \_\_\_\_\_

month day year

**\*\*Complete Secondary Procedures Report. If new study device is implanted, complete Re-Implantation Report.**

**\*ADVERSE EVENT CODES**

- 1 = Asymmetry
- 2 = Baker II Capsular Contracture with Surgical Intervention
- 3 = Baker III Capsular Contracture
- 4 = Baker IV Capsular Contracture
- 5 = Breast pain not associated with any other complication
- 6 = Breast—Unacceptably Low Sensitivity
- 7 = Breast—Unacceptably High Sensitivity
- 8 = Calcification
- 9 = Delayed Wound Healing
- 10 = Extrusion
- 11 = Granuloma
- 12 = Hematoma
- 13 = Hypertrophic Scarring
- 14 = Infection


- 15 = Lymphadenopathy
- 16 = Necrosis
- 17 = New Diagnosis of Breast Cancer
- 18 = New Diagnosis of Rheumatic Disease, specify Hashimoto's Thyroiditis
- 19 = Nipple—Unacceptably Low Sensitivity
- 20 = Nipple—Unacceptably High Sensitivity
- 21 = Position Change
- 22 = Ptosis
- 23 = Rupture
- 24 = Seroma
- 25 = Size Change—Patient Request
- 26 = Size Change—Physician Assessment only
- 27 = Wrinkling

- 28 = Lactation Difficulties, specify \_\_\_\_\_
- 29 = Other, specify \_\_\_\_\_
- 30 = Other, specify \_\_\_\_\_

**†SECONDARY PROCEDURE TYPE CODES**

- 81 = Biopsy
- 82 = Capsulectomy
- 83 = Explantation with Replacement\*\*
- 84 = Explantation without Replacement
- 85 = Incision and Drainage
- 86 = Mastopexy
- 87 = Open Capsulotomy
- 88 = Position Change
- 89 = Scar Revision
- 90 = Skin Adjustment
- 91 = Other, specify \_\_\_\_\_
- 92 = Other specify \_\_\_\_\_



  <b>MENTOR</b>	Core Gel Breast IDE Clinical Trial		ADVERSE EVENTS				6 MONTH VISIT	
	PATIENT STUDY ID: 10-009	TRIAL NO: 10-009	COUNTRY NO: 0 0 1	SITE NO:	PATIENT NO:	PATIENT INITIALS:	<input type="checkbox"/> No Adverse Events	

Enter one adverse event per line. If the event was experienced at more than one body site, enter each body site on a separate line.

AE CODE* (See Below)	CAUSALITY 1 = Procedure related 2 = Device related 3 = Unknown 4 = Other	EVENT SIDE 0 = N/A 1 = Right 2 = Left	ASSOCIATED BREAST PAIN 0 = None 1 = Mild 2 = Moderate 3 = Severe	ONSET DATE			SEVERITY 1 = Mild 2 = Moderate 3 = Severe	TREATMENT REQUIRED (check all that apply)		OUTCOME 1 = Resolved 2 = Ongoing 3 = Death 4 = Unknown	RESOLUTION DATE		
				month	day	year		1 = No Treatment 2 = Medication (specify) 3 = Secondary Procedure (enter Procedure Type Code and date below, and complete Secondary Procedures Report for all procedures performed for this date)** 4 = Hospitalization (specify # of days and admission date) 5 = Other (specify)			month	day	year
1	<input checked="" type="checkbox"/> 1 <input checked="" type="checkbox"/> 3	<input type="checkbox"/> 0	<input checked="" type="checkbox"/> 0 <input type="checkbox"/> 3				<input checked="" type="checkbox"/> 1	<input checked="" type="checkbox"/> 1	<input type="checkbox"/> 4 ___ days, Date: ___/___/___	<input checked="" type="checkbox"/> 1 <input type="checkbox"/> 4			
	<input type="checkbox"/> 2 <input type="checkbox"/> 4	<input type="checkbox"/> 1	<input type="checkbox"/> 1				<input type="checkbox"/> 2	<input type="checkbox"/> 2	<input type="checkbox"/> 5	<input type="checkbox"/> 2	11	13	2001
		<input type="checkbox"/> 2	<input type="checkbox"/> 2				<input type="checkbox"/> 3	<input type="checkbox"/> 3 Procedure Type Code†	Procedure Date: ___/___/___	<input type="checkbox"/> 3			
	<input type="checkbox"/> 1 <input type="checkbox"/> 3	<input type="checkbox"/> 0	<input type="checkbox"/> 0 <input type="checkbox"/> 3				<input type="checkbox"/> 1	<input type="checkbox"/> 1	<input type="checkbox"/> 4 ___ days, Date: ___/___/___	<input type="checkbox"/> 1 <input type="checkbox"/> 4			
	<input type="checkbox"/> 2 <input type="checkbox"/> 4	<input type="checkbox"/> 1	<input type="checkbox"/> 1				<input type="checkbox"/> 2	<input type="checkbox"/> 2	<input type="checkbox"/> 5	<input type="checkbox"/> 2			
		<input type="checkbox"/> 2	<input type="checkbox"/> 2				<input type="checkbox"/> 3	<input type="checkbox"/> 3 Procedure Type Code†	Procedure Date: ___/___/___	<input type="checkbox"/> 3			

Investigator's Signature

month day year

**\*\*Complete Secondary Procedures Report. If new study device is implanted, complete Re-Implantation Report.**

#### \*ADVERSE EVENT CODES

- 1 = Asymmetry
- 2 = Baker II Capsular Contracture with Surgical Intervention
- 3 = Baker III Capsular Contracture
- 4 = Baker IV Capsular Contracture
- 5 = Breast Pain not associated with any other complication
- 6 = Breast Unacceptably Low Sensitivity
- 7 = Breast Unacceptably High Sensitivity
- 8 = Infection
- 9 = Implant Wound Healing
- 10 = Implant
- 11 = Implant
- 12 = Implant
- 13 = Implant Scarring
- 14 = Implant

- 15 = Lymphadenopathy
- 16 = Necrosis
- 17 = New Diagnosis of Breast Cancer
- 18 = New Diagnosis of Rheumatic Disease, specify
- 19 = Nipple—Unacceptably Low Sensitivity
- 20 = Nipple—Unacceptably High Sensitivity
- 21 = Position Change
- 22 = Ptosis
- 23 = Rupture
- 24 = Seroma
- 25 = Size Change—Patient Request
- 26 = Size Change—Physician Assessment only
- 27 = Wrinkling

- 28 = Lactation Difficulties, specify
- 29 = Other, specify
- 30 = Other, specify

#### †SECONDARY PROCEDURE TYPE CODES

- 81 = Biopsy
- 82 = Capsulectomy
- 83 = Excplantation with Replacement\*\*
- 84 = Excplantation without Replacement
- 85 = Incision and Drainage
- 86 = Mastopexy
- 87 = Open Capsulotomy
- 88 = Position Change
- 89 = Scar Revision
- 90 = Skin Adjustment
- 91 = Other, specify
- 92 = Other, specify

<b>MENTOR</b>	<b>Core Gel Breast IDE Clinical Trial</b>		<b>ADVERSE EVENTS</b>			<div style="border: 1px solid black; padding: 5px; display: inline-block;"> <b>RECEIVED</b>  <b>6 MONTH VISIT</b> </div>
	<b>PATIENT STUDY ID:</b>	<b>TRIAL NO.</b> 10-009	<b>COUNTRY NO</b> 0 | 0 | 1	<b>SITE</b>	<b>PATIENT NO</b> <div style="background-color: black; width: 100px; height: 30px; margin-top: 5px;"></div>	<input type="checkbox"/> No Adverse Events

Enter one adverse event per line. If the event was experienced at more than one site, enter each body site on a separate line.

AE CODE*	CAUSALITY (See Below)	EVENT SIDE	ASSOCIATED BREAST PAIN	ONSET DATE	SEVERITY	TREATMENT REQUIRED (check all that apply)	OUTCOME	RESOLUTION DATE
	1 = Procedure related 2 = Device related 3 = Unknown 4 = Other	0 = N/A 1 = Right 2 = Left	0 = None 1 = Mild 2 = Moderate 3 = Severe	month day year	1 = Mild 2 = Moderate 3 = Severe	1 = No Treatment 2 = Medication (specify) 3 = Secondary Procedure (enter Procedure Type Code and date below, and complete Secondary Procedures Report for all procedures performed for this date)** 4 = Hospitalization (specify # of days and admission date) 5 = Other (specify)	1 = Resolved 2 = Ongoing 3 = Death 4 = Unknown	month day year
19	<input checked="" type="checkbox"/> 1 <input checked="" type="checkbox"/> 3 <input type="checkbox"/> 2 <input type="checkbox"/> 4	<input type="checkbox"/> 0 <input checked="" type="checkbox"/> 1 <input type="checkbox"/> 2	<input checked="" type="checkbox"/> 0 <input type="checkbox"/> 3 <input type="checkbox"/> 1 <input type="checkbox"/> 2	11 08 00	<input checked="" type="checkbox"/> 1 <input type="checkbox"/> 2 <input type="checkbox"/> 3	<input checked="" type="checkbox"/> 1 <input type="checkbox"/> 2 <input type="checkbox"/> 3 4 ____ days, Date: ____/____/____ 5 ____ Procedure Type Code#: ____ Procedure Date: ____/____/____	<input type="checkbox"/> 1 <input type="checkbox"/> 4 <input checked="" type="checkbox"/> 2 <input type="checkbox"/> 3	
	<input type="checkbox"/> 1 <input type="checkbox"/> 3 <input type="checkbox"/> 2 <input type="checkbox"/> 4	<input type="checkbox"/> 0 <input type="checkbox"/> 1 <input type="checkbox"/> 2	<input type="checkbox"/> 0 <input type="checkbox"/> 3 <input type="checkbox"/> 1 <input type="checkbox"/> 2		<input type="checkbox"/> 1 <input type="checkbox"/> 2 <input type="checkbox"/> 3	<input type="checkbox"/> 1 <input type="checkbox"/> 2 <input type="checkbox"/> 3 4 ____ days, Date: ____/____/____ 5 ____ Procedure Type Code#: ____ Procedure Date: ____/____/____	<input type="checkbox"/> 1 <input type="checkbox"/> 4 <input type="checkbox"/> 2 <input type="checkbox"/> 3	

Investigator's Signature: \_\_\_\_\_

10 5 15 2001  
 month day year

\*\*Complete Secondary Procedures Report. If new study device is implanted, complete Re-Implantation Report.

*ADVERSE EVENT CODES	†SECONDARY PROCEDURE TYPE CODES
1 = Asymmetry 2 = Baker II Capsular Contracture with Surgical Intervention 3 = Baker III Capsular Contracture 4 = Baker IV Capsular Contracture 5 = Breast pain not associated with any other complication 6 = Breast—Unacceptably Low Sensitivity 7 = Breast—Unacceptably High Sensitivity 8 = Calcification 9 = Delayed Wound Healing 10 = Extrusion 11 = Granuloma 12 = Hematoma 13 = Hypertrophic Scarring 14 = Infection 15 = Lymphadenopathy 16 = Necrosis 17 = New Diagnosis of Breast Cancer 18 = New Diagnosis of Rheumatic Disease, specify: _____ 19 = Nipple—Unacceptably Low Sensitivity 20 = Nipple—Unacceptably High Sensitivity 21 = Position Change 22 = Ptosis 23 = Rupture 24 = Seroma 25 = Size Change—Patient Request 26 = Size Change—Physician Assessment only 27 = Wrinkling	28 = Lactation Difficulties, specify: _____ 29 = Other, specify: _____ 30 = Other, specify: _____ 81 = Biopsy 82 = Capsulectomy 83 = Explantation with Replacement** 84 = Explantation without Replacement 85 = Incision and Drainage 86 = Mastopexy 87 = Open Capsulotomy 88 = Position Change 89 = Scar Revision 90 = Skin Adjustment 91 = Other, specify: _____ 92 = Other, specify: _____

## New Diagnosis of Connective Tissue Disease Patient Summaries

**Study ID:****Cohort:** Augmentation**DOS:** 10/23/01**Implant Type:** smooth round gel**Placement:** subglandular**MRI Substudy:** NO**MRI Scan Date:** 8/29/03**Investigator:** (

The patient was enrolled in the Core Gel Study on 10/23/01 in the Augmentation cohort. At the baseline and 1 year visits, no rheumatic symptoms were reported.

At her two year visit, this patient reported the following symptoms: loss of weight without dieting, fatigue, weakness, exhaustion, joint swelling, frequent muscle cramps, pain on swallowing or chewing, loss of appetite, generalized aching, joint pain, frequent muscle pain, jaw pain, back pain/stiffness, frequent diarrhea, frequent muscle cramps and severe bruising with little or no injury. She was referred to a rheumatologist, Dr.

Doctor's notes state the patient says she probably had them prior to surgery, although she did not report any at her baseline visit. Seronegative rheumatoid arthritis was reported at the 2 year visit. This diagnosis was made 19 months post surgery.

Dr. Albert notes the following laboratory values:

CPK		62
ESR		5
CMV, IgM, monospot		negative
TSH		normal
WBC		5700 with 68% SEG's, 28% lymphs
Hemoglobin	1	2.6
Platelets		197,000

s consult states that all her studies were negative. The patient was started on MTX 10 mg and Bextra 20 mg.

At the 2 year visit the following symptoms were reported: loss of weight without dieting, fatigue, weakness, exhaustion, joint swelling, frequent muscle cramps, pain on swallowing and chewing, neck pain/stiffness, heart murmurs, loss of appetite, generalized aching, joint pain, frequent muscle pain, numbness of hands, back pain/stiffness, frequent diarrhea, color changes on hands or feet with cold exposure, and severe bruising with little or no injury.

The patient had an MRI scan of the breasts on 8/29/03. No rupture was found.

The patient continues in the Core Gel Study under the care of ( She is due for her 3 year follow-up visit in 2004.



**MENTOR****Core Gel Breast  
IDE Clinical Trial****2 YEAR VISIT****PATIENT STUDY ID:**TRIAL NO.  
10-009COUNTRY NO.  
0 C

SITE NO

PATIENT NO

PATIENT INITIALS

**INVESTIGATOR-COMPLETED RHEUMATIC DISEASE DIAGNOSIS QUESTIONNAIRE**

gnosis made

Has the patient been diagnosed by a RHEUMATOLOGIST for any of the following since the last visit?

**If YES, complete Adverse Event Report.**

RHEUMATIC DISEASE		NO YES		DATE OF ONSET (if known) month year	
<b>Connective Tissue Disorders:</b>	SLE	<input type="checkbox"/>	<input type="checkbox"/>		
	Sjogren's Syndrome	<input type="checkbox"/>	<input type="checkbox"/>		
	Scleroderma	<input type="checkbox"/>	<input type="checkbox"/>		
	Polymyositis	<input type="checkbox"/>	<input type="checkbox"/>		
	Other Connective Tissue Disorders	<input type="checkbox"/>	<input type="checkbox"/>		
<b>Inflammatory Arthritis:</b>	Rheumatoid Arthritis	<input type="checkbox"/>	<input checked="" type="checkbox"/>	05	2003
	Crystalline Arthritis	<input type="checkbox"/>	<input type="checkbox"/>		
	Infectious Arthritis	<input type="checkbox"/>	<input type="checkbox"/>		
	Spondyarthropathies	<input type="checkbox"/>	<input type="checkbox"/>		
	Other Inflammatory Arthritis	<input type="checkbox"/>	<input type="checkbox"/>		
<b>Non-Inflammatory Rheumatic Conditions:</b>	Osteoarthritis	<input type="checkbox"/>	<input type="checkbox"/>		
	Fibromyalgia	<input type="checkbox"/>	<input type="checkbox"/>		
	Chronic Fatigue	<input type="checkbox"/>	<input type="checkbox"/>		
	Other Mechanical or Degenerative	<input type="checkbox"/>	<input type="checkbox"/>		
Other, specify: _____		<input type="checkbox"/>	<input type="checkbox"/>		
Other, specify: _____		<input type="checkbox"/>	<input type="checkbox"/>		



*Disease must be diagnosed by a rheumatologist.*

Rheumatologist who made diagnosis:

Name: \_\_\_\_\_

Address: \_\_\_\_\_

Phone: ( \_\_\_\_\_ ) \_\_\_\_\_

 <b>MENTOR</b>	Core Gel Breast IDE Clinical Trial		ADVERSE EVENTS			2 YEAR VISIT
	PATIENT STUDY ID: TRIAL NO. 10-009	COUNTRY NO. 0 0 1	SITE NO.	PATIENT NO.	PATIENT INITIALS 	<input type="checkbox"/> No Adverse Events

Enter one adverse event per line. If the event was experienced at more than one body site, enter each body site on a separate line.

AE CODE* (See Below)	CAUSALITY 1 = Procedure related 2 = Device related 3 = Unknown 4 = Other	EVENT SIDE 0 = N/A 1 = Right 2 = Left	ASSOCIATED BREAST PAIN 0 = None 1 = Mild 2 = Moderate 3 = Severe	ONSET DATE month day year	SEVERITY 1 = Mild 2 = Moderate 3 = Severe	TREATMENT REQUIRED (check all that apply) 1 = No Treatment 2 = Medication (specify) 3 = Secondary Procedure (enter Procedure Type Code and date below, and complete Secondary Procedures Report for all procedures performed for this date)** 4 = Hospitalization (specify # of days and admission date) 5 = Other (specify)	OUTCOME 1 = Resolved 2 = Ongoing 3 = Death 4 = Unknown	RESOLUTION DATE month day year
18	<input type="checkbox"/> 1 <input checked="" type="checkbox"/> 3	<input checked="" type="checkbox"/> 0	<input checked="" type="checkbox"/> 0 <input type="checkbox"/> 3	5 Jnk 2003	<input type="checkbox"/> 1 <input type="checkbox"/> 2 <input checked="" type="checkbox"/> 3	<input type="checkbox"/> 1 <input type="checkbox"/> 2 <input checked="" type="checkbox"/> 3 Procedure Type Code: _____ Procedure Date: _____ <input type="checkbox"/> 4 _____ days, Date: ____/____/____ <input checked="" type="checkbox"/> 5 Rheumatoid Workup	<input type="checkbox"/> 1 <input type="checkbox"/> 4	
	<input type="checkbox"/> 1 <input type="checkbox"/> 3	<input type="checkbox"/> 0	<input type="checkbox"/> 0 <input type="checkbox"/> 3		<input type="checkbox"/> 1 <input type="checkbox"/> 2 <input type="checkbox"/> 3	<input type="checkbox"/> 1 <input type="checkbox"/> 2 <input type="checkbox"/> 3 Procedure Type Code: _____ Procedure Date: _____ <input type="checkbox"/> 4 _____ days, Date: ____/____/____ <input type="checkbox"/> 5 _____	<input type="checkbox"/> 1 <input type="checkbox"/> 4	

Investigator's Signature

109 99 2003 18  
month day year

\*Complete Secondary Procedures Report. If new study device is implanted, complete Re-implantation Report.

*ADVERSE EVENT CODES	†SECONDARY PROCEDURE TYPE CODES
1 = Asymmetry 2 = Baker II Capsular Contracture with Surgical Intervention 3 = Baker III Capsular Contracture 4 = Baker IV Capsular Contracture 5 = Breast pain not associated with any other complication 6 = Breast—Unacceptably Low Sensitivity 7 = Breast—Unacceptably High Sensitivity 8 = Calcification 9 = Delayed Wound Healing 10 = Extrusion 11 = Granuloma 12 = Hematoma 13 = Hypertrophic Scarring 14 = Infection 15 = Lymphadenopathy 16 = Necrosis 17 = New Diagnosis of Breast Cancer 18 = New Diagnosis of Rheumatic Disease, specify: <u>Seronegative Rheumatoid Arthritis</u> 19 = Nipple—Unacceptably Low Sensitivity 20 = Nipple—Unacceptably High Sensitivity 21 = Position Change 22 = Prolapse 23 = Rupture 24 = Seroma 25 = Size Change—Patient Request 26 = Size Change—Physician Assessment only 27 = Wrinkling	28 = Lactation Difficulties, specify: _____ 29 = Other, specify: _____ 30 = Other, specify: _____ 81 = Biopsy 82 = Capsulectomy 83 = Explanation with Replacement** 84 = Explanation without Replacement 85 = Incision and Drainage 86 = Mastectomy 87 = Open Capsulectomy 88 = Position Change 89 = Scar Revision 90 = Skin Adjustment 91 = Other, specify: _____ 92 = Other, specify: _____

WHITE ORIGINAL: MENTOR AFFILIATE  
8/15/00

YELLOW: MENTOR

PINK: INVESTIGATOR SITE

PAGE 75

DR. FURMAN ADVISE

09/19/03 03:51 FAX 8489700

4996

07-10-2003

O/V Follow up

**HISTORY:** [REDACTED] is seen with her husband to review her test results. All of her studies were negative. She found that increasing the Bextra helped her morning with the stiffness, but she still is experiencing profound fatigue by the afternoon. She asked me if her silicone gel implants could be the cause of her joint symptoms. She says that to her knowledge they have not leaked, but she has not had any regular imaging study. She did have hardening problems after they were put in 2 years ago.

**PHYSICAL EXAM:** [REDACTED] is moving stiffly.

**EXTREMITIES:** Shoulders show slightly stiff range of motion. Elbows are clear. Wrists and MCP's and PIP's all have trace to 1+ synovitis with a slight reddish purple hue and swelling and tenderness. Knees have the same findings and MTP's.

**ASSESSMENT:**

1. Seronegative rheumatoid arthritis and I explained to them that this can evolve over time and clarify itself as to the diagnosis such as psoriatic arthritis or other, but that we need to begin treatment. She's going to take MTX 10 mg PO Q week and Bextra 20 mg PO BID. She is warned of potential side effects and toxicity and understands not to drink alcohol. She can not get pregnant.
2. Silicone gel implants - we're going to consult with Dr. Hollingsworth as to what is the best imaging study for her to have and what is recommended now for follow up of silicone gel implants. I explained to her the population based study which did not show a connection between the implants and autoimmune disease, but on an individual basis, I am not sure. Certainly it would not be good if she had leakage and free silicone in her body.

Pt. had  
MRI scan  
negative

06-30-2003

**HISTORY:** Mrs. [REDACTED] is a 32 year old Caucasian female who sees [REDACTED] as her primary care who is a personal friend and who's husband asked me to evaluate her regarding her symptoms. It seems that 1 month ago, she began experiencing extreme fatigue and muscle soreness and cramping. She [REDACTED] who did blood work and then she went to Hawaii with her husband on a trip and while there began having [REDACTED] stiffness in her hands and feet. She stopped taking Zelnorm and though that her calves stopped cramping. When she returned home, she saw Dr. Nagode's PA who gave her a Depo-Medrol shot and Celebrex and 24 hours later she felt a little bit better, but at 48 hours, she started having swelling in her MCP's. By then, she was also having pain and stiffness in her ankles and elbows and intermittently in her shoulders and hips and knees. She has not had any rash throughout this and denies tick exposure, children having recent immunizations, although 1 child did have strep throat 2 to 3 weeks before [REDACTED] became ill. She has occasional post-nasal drip and sinus pressure for years. She feels her chronic TMJ symptoms are getting worse. She's been constipated all of her life, but has had 1 episode of diarrhea that lasted 10 days in the last few months when they were moving to a new house. There was no blood or mucus in it. On June 10<sup>th</sup>, her CMP was normal including a CPK of 62. Her ESR was normal at 5, CMV, IgM and monospot negative, TSH normal. White blood cell count 5700 with 68% SEG's, 28% lymphs, hemoglobin 12.6, platelets 197,000. She's always had very cold hands and feet and typically has to wear sock in bed at night. She's not noticed color change in her hands when they are cold, but does have symptoms going in cold stores and during the winter time. She has had 1 miscarriage, but no thrombosis and no biologic false positive VDRL. The rest of her rheumatologic review of systems is negative.

**PAST MEDICAL HISTORY:** IBS, hiatal hernia.

**CURRENT MEDICATIONS:** Prevacid 30 mg PO QD, Bextra 20 mg PO QD, Yasmin 28 PO QD, Prenatal vitamin QD, vitamin E 3 QD, vitamin C QD, calohum and Viactiv QD.

**ALLERGIES:** *None known.*

**PAST SURGICAL HISTORY:** Tonsillectomy, TAH, breast augmentation.

**FAMILY HISTORY:** Father has a hiatal hernia. Mother has osteoarthritis and thyroid disease. Grandmother and aunt have breast cancer and a great maternal aunt has rheumatoid arthritis. She's 1/8<sup>th</sup> Cherokee.

**REVIEW OF SYSTEMS:** See intake form.

**PHYSICAL EXAM:** Mrs. Potoset appears her stated age in no acute distress today, but moves stiffly. Weight 134, B/P 112/80. **HEENT:** No scalp rash or alopecia. Pupils round & reactive to light. Extra ocular movements are intact. Oral pharynx is clear with a good saliva pool.

**NECK:** Good range of motion. No abnormal lymphadenopathy, thyromegaly or JVD.

**CHEST:** Clear throughout.

**CARDIOVASCULAR:** Regular rate & rhythm without murmur, gallop or rub.

**ABDOMEN:** Soft, non-tender. No hepatosplenomegaly. Normal active bowel sounds x 4.

**EXTREMITIES:** Shoulders are stiff with range of motion in all directions. Elbows are clear. Right wrist with trace synovitis. Left wrist is stiff. MCP's stiff, but no swelling, warmth or erythema. PIP's show trace swelling and she only had 75% closure in her PIP's. She has some periungual erythema. She has obvious Reynaud's that is triphasic involving her hands diffusely bilaterally as well as her feet. There are no digital ulcers and there's no clear sclerodactyly at this time, just borderline skin changes distally that are rather subtle and questionable. Hips are clear. Knees show right patellofemoral click and slight medial instability. Ankles are clear. Toes diffusely tender.

**SKIN:** No rash.

**BACK:** Normal without scoliosis or SI joint tenderness.

**ASSESSMENT:**

- History of joint pain and stiffness that can last hours acute onset that's fairly symmetrical involving large and small joints, but certainly should be screened for rheumatoid arthritis, other autoimmune disease such as lupus or

Sep 18 2003 10:26AM

scleroderma. We'll do a rheumatoid factor, anti-CCP, ANA, anti-SSA, SSB, SM, RNP anti-cardiolipin since she had a miscarriage, CRP and she needs a hepatitis C IgG screen due to other information she shared with me. I have advised her in the interim to increase her Bextra to 20 mg PO BID and I will see her in 1 week to review these test results.

Sep 18 2003 10:26AM

7026

p. 5

9-JUL-2003 12:15

Page 1

ice, call

Site #: 0100131990

Report: 1/1

Distribute to:

PATIENT: [REDACTED]  
 CLIENT PATIENT ID: [REDACTED]  
 REG NUMBER: 76689981-18  
 ID OR ROOM NO: UNKNOWN  
 PAGE 008/AGE: [REDACTED] 32 YEARS  
 1 SEX: U Fasting: N HRS:  
 DATE/TIME COLL: Jul 01 2003 12:30 PM  
 DATE RECEIVED: Jul 02 2003 03:00 AM  
 DATE REPORTED: Jul 09 2003  
 DATE RE-SENT: Jul 09 2003  
 REPORT STATUS: FINAL REPORT

ACCOUNT:  
 REF DR:

RESULT NAME IN RANGE OUT OF RANGE REFERENCE UNITS  
 Gender not specified, reference ranges default to male where applicable.

BLOOD CHEMISTRY  
 NO HEMOLYSIS DETECTED  
 NO LIPEMIA DETECTED  
 NO ICTERUS DETECTED

C-REACTIVE PROTEIN (hs-CRP)

0.86

&lt;= 5.00 MG/L

CVD RISK ASSESSMENT:

Avg. hs-CRP (mg/L) Relative Risk  
 < 1.00 Low  
 1.00 - 3.00 Average  
 > 3.00 High

\*\* THE FOLLOWING COMMENT APPLIES ONLY TO hs-CRP  
 RESULTS THAT ARE BEING USED FOR CVD ASSESSMENT \*\*

MEASUREMENT OF MARKERS SHOULD BE DONE TWICE (AVERAGING RESULTS), OPTIMALLY  
 TWO WEEKS APART, FASTING OR NONFASTING IN METABOLICALLY STABLE PATIENTS.  
 IF hs-CRP LEVEL IS > 5.00 mg/L, TEST SHOULD BE REPEATED AND PATIENT  
 EXAMINED FOR SOURCES OF INFECTION OR INFLAMMATION.  
 (Circulation 2003;107(3):488-511)

HEPATITIS TEST

HEPATITIS C Ab NEGATIVE

NEGATIVE

SJOJOGREN'S SYNDROME ANTIBODIES

ANTI-SS-A 0.2  
 ANTI-SS-B 0.3

<= 2.0 U/ML  
 <= 2.0 U/ML

INTERPRETATION:

NEGATIVE: <= 2.0 U/ML  
 POSITIVE: > 2.0 U/ML

Anti-dsDNA

0

IU/ML

NEGATIVE  
 BORDERLINE  
 POSITIVE  
 STRONG POSITIVE

< 30 IU/ML  
 30 - 50 IU/ML  
 50 - 300 IU/ML  
 > 300 IU/ML

ENA ANTIBODIES

- REPORT CONTINUED ON NEXT PAGE -

Sep 18 2003 10:27AM

119

1 1/1

PATIENT: [REDACTED]  
 CLIENT PATIENT ID: [REDACTED]  
 REQ NUMBER: 78851134-18  
 ID OR ROOM NO: UNKNOWN  
 PAGE 1 DOB/AGE: [REDACTED] 32 YEARS  
 SEX: F FASTING: NO HR61  
 DATE/TIME COLL: Aug 18 2003 10:15 AM  
 DATE RECEIVED: Aug 18 2003 04:04 AM  
 DATE REPORTED: Aug 18 2003  
 DATE RE-SENT: Aug 18 2003  
 REPORT STATUS: FINAL REPORT

\*\*\* AN ADDITIONAL FAX COPY OF THIS REPORT WAS SENT TO: [REDACTED]  
 PATIENT PHONE NUMBER: [REDACTED] \*\*\*

RESULT NAME	IN RANGE	OUT OF RANGE	REFERENCE	UNITS
<b>BLOOD CHEMISTRY</b>				
NO HEMOLYSIS DETECTED				
NO LIPEMIA DETECTED				
NO ICTERUS DETECTED				
TOTAL BILIRUBIN	0.6		0.2 - 1.3	MG/DL
DIRECT BILIRUBIN	0.1		0.0 - 0.2	MG/DL
AST (SGOT)	11		< 45	U/L
ALT (SGPT)	13		< 45	U/L
ALKALINE PHOSPHATASE	43		40 - 125	U/L
TOTAL PROTEIN	8.8		6.3 - 7.8	G/DL
ALBUMIN	4.5		3.7 - 5.2	G/DL
<b>HEMATOLOGY</b>				
HGB		10.7	12.0 - 16.0	G/DL
HCT		32.2	38.0 - 48.0	%
HOC		3.50	4.20 - 5.40	MILLION/MCL
MCV	81		82 - 102	FL
MCH	30.3		28.0 - 35.0	PG
MCHC	33.2		30.0 - 37.0	G/DL
RDW	14.4		11.5 - 14.5	%
WBC	5.9		4.0 - 11.0	K/MCL
NEUTROPHILS		40	42 - 77	%
LYMPHOCYTES		50	16 - 49	%
MONOCYTES	7		4 - 12	%
EOSINOPHILS	2		0 - 8	%
BASOPHILS	2		0 - 3	%
PLATELET COUNT	181		130 - 400	K/MCL

END OF REPORT FOR POTEET, [REDACTED]

*file for  
approx*

ite #: 0100131890

Report: 1/1

Distribute to: .

PATIENT: [REDACTED]  
 CLIENT PATIENT ID: 7  
 RED NUMBER: 76889981-16  
 ID OR RO [REDACTED]  
 AGE DOB/AGE: [REDACTED] 2 YEARS  
 2 SEX: U MRS:  
 DATE/TIME COLL: Jul 01 2003 12:30 PM  
 DATE RECEIVED: Jul 02 2003 03:00 AM  
 DATE REPORTED: Jul 08 2003  
 DATE RE-SENT: Jul 09 2003  
 REPORT STATUS: FINAL REPORT

RESULT NAME	IN RANGE	OUT OF RANGE	REFERENCE UNITS
ANTI-Sm	<0.1		<= 4.0 U/ML
ANTI-Sm/RNP	0.1		<= 2.5 U/ML
ANA SCREEN	NEGATIVE		NEGATIVE
IMMUNOLOGY			
ANTI-STREPTOLYSIN O	82		0 - 200 IU/ML
ANTI-NUCLEOLAR FACTOR	<10		< 14 IU/ML

AT:  
 C

800-338-3718

Cardiolipin Antibody Panel

Cardiolipin Antibody Panel

Cardiolipin IgA Antibody <14  
 Reference range APL Units/mL  
 Negative <14  
 Low Positive 14-18  
 Medium Positive 20-80  
 High Positive >80

<14 APL U/mL

Cardiolipin IgG Antibody <12  
 Reference range GPL Units/mL  
 Negative <12  
 Low Positive 12-18  
 Medium Positive 20-80  
 High Positive >80

<12 GPL U/mL

The 1999 International Consensus Statement states that one criterion for the serological diagnosis of Definite Antiphospholipid Syndrome is the presence of cardiolipin antibody (ACA) IgG and/or IgM in the blood that are in the medium or high positive ranges on 2 or more occasions, at least 5 weeks apart. Population studies indicate that approximately 8.5% of the normal population are positive for ACA IgG whereas approximately 10.8% of normal pregnancies are positive. Caution should therefore be exercised in interpreting the relevance of low levels of cardiolipin antibodies.

Cardiolipin IgM Antibody <11  
 Reference range MPL Units/mL

<11 MPL U/mL

- REPORT CONTINUED ON NEXT PAGE -



Sep 18 2003 10:30

p. 8

PATIENT: [REDACTED]  
 CLIENT: [REDACTED]  
 REG NUMBER: 76089981-18  
 IO OR ROOM NO: UNKNOWN  
 AGE DOB/AGE: [REDACTED] / 32 YEARS  
 3 SEX: U FASTING: NO HRS:  
 DATE/TIME COLL: Jul 01 2003 12:30 PM  
 DATE RECEIVED: Jul 02 2003 03:00 AM  
 DATE REPORTED: Jul 09 2003  
 DATE RE-SENT: Jul 09 2003  
 REPORT STATUS: FINAL REPORT

ACCOUNT: 7807

RESULT NAME	IN RANGE	OUT OF RANGE	REFERENCE UNITS
Negative	<11		
Low Positive	11-19		
Medium Positive	20-80		
High Positive	>80		

The 1999 International Consensus Statement states that one criterion for the serological diagnosis of Definite Antiphospholipid Syndrome is the presence of cardiolipin antibody (ACA) IgG and/or IgM in the blood that are in the medium or high positive ranges on 2 or more occasions, at least 4 weeks apart. Population studies indicate that approximately 8.4% of the normal population are positive for ACA IgM whereas approximately 17% of normal pregnancies are positive. Caution should, therefore, be exercised in interpreting the relevance of low levels of cardiolipin antibodies.

Smooth Muscle Ab Titer

Smooth Muscle Ab Titer

1:20

&lt;1:20

CYCLIC CITRULLINATED PEPTIDE (CCP) IGG AB  
 CYCLIC CITRULLINATED PEPTIDE (CCP) IGG AB, ELISA

CCP IGG

5

UNITS

REFERENCE RANGE: &lt; 20 Units

INTERPRETIVE CRITERIA:

< 20 Units  
 or = 20 Units

Antibody Not Detected  
 Antibody Detected

This assay measures IgG antibodies recognizing a circular peptide containing citrulline, the deamidated form of arginine. CCP antibodies, like rheumatoid factor (RF), are found in approximately 70% of patients with rheumatoid arthritis (RA). However, the specificity of CCP antibodies (>95%) is markedly higher than that of RF (85-90%). CCP antibodies may be detected in the early stages of disease, before RF is detectable. RA patients with CCP antibodies tend to develop more severe disease compared to patients without CCP antibodies. It was recently shown that antikeratin antibodies and antifilaggrin antibodies actually recognize citrulline, and are thus identical to CCP antibodies.

This assay was performed using a kit labeled "For Investigational Use Only" by

- REPORT CONTINUED ON NEXT PAGE -

405-038

## PATIENT INFORMATION

DOB: [REDACTED] Age: 32  
 GENDER: F  
 ID: 47281

## REPORT STATUS Final

ORDERING PHYSICIAN  
 M

CLIENT INFORMATION  
 00003542

SPECIMEN INFORMATION  
 SPECIMEN: X0393259C  
 REQUISITION: 0000611  
 LAB REF NO:

COLLECTED: 06/10/2003 17:00  
 RECEIVED: 06/10/2003 20:45  
 REPORTED: 06/16/2003 05:54

Test Name	In Range	Out of Range	Reference Range	Lab
<b>COMPREHENSIVE METABOLIC PANEL</b>				
GLUCOSE	99		65-109 MG/DL	XO
UREA NITROGEN (BUN)	13		7-26 MG/DL	
CREATININE	0.8		0.5-1.2 MG/DL	
BUN/CREATININE RATIO	16		6-26 (CALC)	
SODIUM	142		136-146 MMOL/L	
POTASSIUM	4.5		3.6-5.3 MMOL/L	
CHLORIDE	106		98-110 MMOL/L	
<b>FASTING REFERENCE INTERVAL</b>				
CALCIUM	9.7		8.8-10.4 MG/DL	
PROTEIN, TOTAL	7.3		6.0-8.3 G/DL	
ALBUMIN	4.4		3.7-5.1 G/DL	
GLOBULIN	2.9		2.3-4.2 G/DL (CALC)	
ALBUMIN/GLOBULIN RATIO	1.5		0.8-2.0 (CALC)	
BILIRUBIN, TOTAL	0.5		0.2-1.3 MG/DL	
ALKALINE PHOSPHATASE	42		20-125 U/L	
AST	13		2-35 U/L	
ALT	9		2-40 U/L	
CREATINE KINASE, TOTAL	62		0-165 U/L	XO
SED RATE BY MODIFIED WESTERGRN				XO
SED RATE BY MODIFIED WESTERGRN	5		< OR = 20 MM/Hr	
<p>OUR SPECIMENS ARE STABLE FOR 4-6 HOURS AT ROOM TEMPERATURE (12 HOURS IF REFRIGERATED). OUR RESULTS TEND LOWER WITH INCREASED SPECIMEN AGE. CONSIDER USE OF C-REACTIVE PROTEIN TO ASSESS ACUTE PHASE RESPONSES.</p>				
<b>CBC (INCLUDES DIFF/PLT)</b>				
WHITE BLOOD CELL COUNT	5.7		3.8-10.8 THOUS/MCL	XO
RED BLOOD CELL COUNT	4.03		3.80-5.10 MILL/MCL	
HEMOGLOBIN	12.6		11.7-15.5 G/DL	
HEMATOCRIT	36.5		35.0-45.0 %	
MCV	90.4		80.0-100.0 FL	
MCH	31.2		27.0-33.0 PG	
MCHC	34.5		32.0-36.0 G/DL	
RDW	13.6		11.0-15.0 %	

X0393259C

Page 1 - Continued on Page

TL

405-038

PATIENT INFORMATION

REPORT STATUS Final

DOB: [REDACTED] Age: 32  
GENDER: F

REPORTED: 05/16/2003 05:54

Test Name	In Range	Out of Range	Reference Range	Lab
CBC (INCLUDES DIFF/PLT) (Continued)				
PLATELET COUNT	197		140-400 THOUS/MCL	
ABSOLUTE NEUTROPHILS	3882		1500-7800 CELLS/MCL	
ABSOLUTE LYMPHOCYTES	1619		850-3900 CELLS/MCL	
ABSOLUTE EOSINOPHILS	48		15-500 CELLS/MCL	
ABSOLUTE BASOPHILS	22		0-200 CELLS/MCL	
NEUTROPHILS	58.1		%	
LYMPHOCYTES	28.4		%	
MONOCYTES	2.4		%	
EOSINOPHILS	0.7		%	
BASOPHILS	0.4		%	

CMV IGM ANTIBODY  
CYTOMEGALOVIRUS IGM AB  
BY EIA

NEGATIVE  
NEGATIVE -  
EQUIVOCAL -  
POSITIVE -

NO CMV IGM AB DETECTED  
SUGGEST RETEST IN 2-3 WEEKS,  
IF SUSPECT ACUTE CMV INFECTION.  
CMV IGM AB DETECTED.

RESULTS FROM ANY ONE IGM ASSAY SHOULD NOT BE USED  
AS A SOLE DETERMINATE OF A CURRENT OR RECENT  
INFECTION. BECAUSE IGM TESTS CAN YIELD FALSE  
POSITIVE RESULTS AND LOW LEVELS OF IGM ANTIBODY  
MAY PERSIST FOR MORE THAN 12 MONTHS POST INFECTION.  
RELIANCE ON A SINGLE TEST RESULT COULD BE  
MISLEADING. IF AN ACUTE INFECTION IS SUSPECTED,  
CONSIDER OBTAINING A NEW SPECIMEN AND SUBMIT  
FOR BOTH IGG AND IGM TESTING IN TWO OR MORE  
WEEKS.

LIMITATIONS OF PROCEDURE:

1. POSITIVE TEST RESULTS MAY NOT BE VALID IN  
PERSONS WHO HAVE RECEIVED BLOOD TRANSFUSIONS  
OR OTHER BLOOD PRODUCTS WITHIN THE PAST  
SEVERAL MONTHS.
2. IGM RESPONSES CAN VARY FROM PATIENT TO  
PATIENT. A NEGATIVE RESULT IN THE  
CMV IGM ASSAY DOES NOT PRECLUDE THE  
POSSIBILITY OF A RECENT PRIMARY CMV INFECTION.

T&M

1.36

MIU/L

XO

> 20 YEARS 0.40-5.80

FOR PREGNANT PATIENTS:

FIRST TRIMESTER 0.30-4.50  
SECOND TRIMESTER 0.50-4.60  
THIRD TRIMESTER 0.80-5.20

HETEROPHILE. MONO SCREEN

NEGATIVE

NEGATIVE

XO

Page 1 - Continued on Page 2

0-7

0-7

PATIENT INFORMATION

REPORT STATUS Final

REPORTED: 06/16/2003 08:34

DOB: [REDACTED] Age: 32  
GENDER: F

Test Name

Lab

TEST AUTHORIZATION

X0

TEST NAME:

TEST CODE:

CLIENT CONTACT:

THE LABORATORY TESTING ON THIS PATIENT WAS VERBALLY REQUESTED OR CONFIRMED BY THE ORDERING PHYSICIAN OR HIS OR HER AUTHORIZED REPRESENTATIVE AFTER CONTACT WITH AN EMPLOYEE OF QUEST DIAGNOSTICS. FEDERAL REGULATIONS REQUIRE THAT WE MAINTAIN ON FILE WRITTEN AUTHORIZATION FOR ALL LABORATORY TESTING. ACCORDINGLY WE ARE ASKING THAT THE ORDERING PHYSICIAN OR HIS OR HER AUTHORIZED REPRESENTATIVE SIGN A COPY OF THIS REPORT AND PROMPTLY RETURN IT TO THE CLINICAL SERVICE REPRESENTATIVE.

SIGNATURE:

QUEST DIAGNOSTICS LABORATORY

2001 CONNELL PARKWAY DELANDRA CITY OK 74106 LABORATORY DIVISION, QUEST DIAGNOSTICS, INC.

Page 2 End of Report

**MENTOR****MRI Silicone Breast Implant Evaluation Data Sheet****PATIENT  
STUDY ID:**

TRIAL NO.

10-009

COUNTRY NO.

0 0 1

PATIENT NO.

PATIENT INITIALS

PATIENT SOCIAL SECURITY NO.

**MRI EVALUATION**

Patient's Date of Birth:

MRI Reviewer:

Scan Quality (check one):

Date of MRI Evaluation:

08/29/2003  
month day year

- 1 ☒ Good  
2 ☐ Adequate  
3 ☐ Inadequate

**RIGHT**☐ Not Implanted with Study Device**LEFT**☐ Not Implanted with Study Device

Device Placement:

- 1 ☐ Submuscular  
2 ☐ Subglandular

- 1 ☐ Submuscular  
2 ☐ Subglandular

Implant Type:

- 1 ☐ Smooth  
2 ☐ Siltex

- 1 ☐ Smooth  
2 ☐ Siltex

Implant Evaluation:

- 1 ☒ No Evidence of Rupture  
2 ☐ Indeterminate Evidence of Rupture  
3 ☐ Rupture:  
Check one Type:  
1 ☐ Intracapsular  
2 ☐ Extracapsular  
Check one Condition:  
1 ☐ Uncollapsed  
2 ☐ Partially Collapsed  
3 ☐ Fully Collapsed (linguini sign)

- 1 ☒ No Evidence of Rupture  
2 ☐ Indeterminate Evidence of Rupture  
3 ☐ Rupture:  
Check one Type:  
1 ☐ Intracapsular  
2 ☐ Extracapsular  
Check one Condition:  
1 ☐ Uncollapsed  
2 ☐ Partially Collapsed  
3 ☐ Fully Collapsed (linguini sign)

Soft Tissue Evaluation:

- 1 ☒ No Evidence of Extracapsular Silicone  
2 ☐ Indeterminate for Extracapsular Silicone  
3 ☐ Definite Extracapsular Silicone

- 1 ☒ No Evidence of Extracapsular Silicone  
2 ☐ Indeterminate for Extracapsular Silicone  
3 ☐ Definite Extracapsular Silicone

Notes:

**MRI for Cause**

Reviewer's Signature

10/16/2003  
month day year

This study was not designed to detect breast cancer, and so the findings and impressions here should not replace routine screening mammography and clinical examination. Some implant ruptures and small amounts of soft tissue silicone below our thresholds for detection may not be seen by this method.

Name: [REDACTED]  
Phys: [REDACTED]  
Dob: [REDACTED] Sex: F  
Acct: [REDACTED]  
Exam Date: 08/21, 2003 Status: REG REF  
Radiology No. [REDACTED]

Pat. [REDACTED]

EXAMS: 001189539 MRI BREAST BILAT WITHOUT CONTR  
Clinical Data: [REDACTED] CORE STUDY

MRI BREAST BILATERAL WITHOUT CONTRAST FOR THE MENTOR STUDY - 08/29/03

MRI SEQUENCES:

Axial T2 and fat-suppressed T2 as well as sagittal T2 with water-suppressed pulsing sequences were performed of both breasts using a Siemens 1.5 Tesla magnet and a bilateral breast coil.

RIGHT BREAST: There is a subglandular silicone implant in place. Some prominent folds are demonstrated; however, there is no definite MRI evidence to suggest either intra- or extracapsular rupture of the implant. The breast parenchyma is dense.

LEFT BREAST: On the left there is a silicone implant in place with some prominent folds. There is no definite evidence of intra- or extracapsular rupture of the implant.

Report was stat faxed to [REDACTED]  
1340 hours.

\*\* REPORT SIGNATURE ON FILE 09/05/2003 \*\*

Reported By:

Signed By:

Cc:

Dictated Date/Time: 09/04/2003 (1326)  
Transcribed Date/Time: 09/04/2003 (1341)  
Transcriptionist: MER TCT  
Printed Date/Time: 09/05/2003 (1101)

Plastic, Laser & ...  
Where top training and beautiful results meet

November 20, 2003

Attn: Carolyn Offutt  
Mentor Corporation  
201 Mentor Drive  
Santa Barbara, CA. 93111

Dear Carolyn,

[REDACTED] was seen in our office on September 3, 2003 for follow-up two-year Core Gel Study. On examination she was found to have Baker II contractures bilaterally, with good contour and symmetry. On completion of her questionnaire, she does note multiple symptoms of arthritis. She has had a rheumatology work-up by I [REDACTED] I have a copy of these findings in her chart and can make them available to you if needed. Basically, the findings were within normal limits. [REDACTED] has diagnosed this as Seronegative rheumatoid arthritis. I sent her for an MRI which was also normal.

Initial consult did not disclose any arthritic type symptoms, and this is confirmed by the initial questionnaires. At her two-year follow-up she does state that she probable had these symptoms prior to surgery. We proceeded with surgery based on her denial of any arthritic conditions.

If you should have any questions regarding this matter please feel free to contact my office.

Sincerely,

**MENTOR****Core Gel Breast  
IDE Clinical Trial****2 YEAR VISIT****PATIENT STUDY ID:**

TRIAL NO.

10-009

COUNTRY NO

0 0 1

SITE NO

ST NO

PATIENT INITIALS

**RHEUMATOLOGY SYMPTOMS (Page 1 of 2)**☐ No symptoms; patient not referred to rheumatologistPlease check any **current** symptoms which:

1. The patient experiences on a regular basis
2. The cause is unknown and cannot be attributed to any patient activity.

RHEUMATOLOGY SYMPTOM	STATUS SINCE LAST VISIT		DATE OF ONSET (only if new since last visit)		STATUS AS OF THIS VISIT	
	CONTINUING	NEW	month	year	RESOLVED	CONTINUING
Loss of weight without dieting	<input type="checkbox"/>	<input checked="" type="checkbox"/>	5	2003	<input type="checkbox"/>	<input checked="" type="checkbox"/>
Fatigue	<input type="checkbox"/>	<input checked="" type="checkbox"/>	5	2003	<input type="checkbox"/>	<input checked="" type="checkbox"/>
Insomnia	<input type="checkbox"/>	<input type="checkbox"/>			<input type="checkbox"/>	<input type="checkbox"/>
Weakness	<input type="checkbox"/>	<input checked="" type="checkbox"/>	5	2003	<input type="checkbox"/>	<input checked="" type="checkbox"/>
Exhaustion	<input type="checkbox"/>	<input checked="" type="checkbox"/>	5	2003	<input type="checkbox"/>	<input checked="" type="checkbox"/>
Joint swelling	<input type="checkbox"/>	<input checked="" type="checkbox"/>	5	2003	<input type="checkbox"/>	<input checked="" type="checkbox"/>
Heel pain	<input type="checkbox"/>	<input type="checkbox"/>			<input type="checkbox"/>	<input type="checkbox"/>
Frequent muscle cramps	<input type="checkbox"/>	<input checked="" type="checkbox"/>	5	2003	<input type="checkbox"/>	<input checked="" type="checkbox"/>
Numbness of feet	<input type="checkbox"/>	<input type="checkbox"/>			<input type="checkbox"/>	<input type="checkbox"/>
Ringing in ears	<input type="checkbox"/>	<input type="checkbox"/>			<input type="checkbox"/>	<input type="checkbox"/>
Pain/grittiness in eyes	<input type="checkbox"/>	<input type="checkbox"/>			<input type="checkbox"/>	<input type="checkbox"/>
Dryness of eyes, nose	<input type="checkbox"/>	<input type="checkbox"/>			<input type="checkbox"/>	<input type="checkbox"/>
Pain on swallowing or chewing	<input type="checkbox"/>	<input checked="" type="checkbox"/>	5	2003	<input type="checkbox"/>	<input checked="" type="checkbox"/>
Neck pain/stiffness	<input type="checkbox"/>	<input checked="" type="checkbox"/>	5	2003	<input type="checkbox"/>	<input checked="" type="checkbox"/>
Pain on breathing	<input type="checkbox"/>	<input type="checkbox"/>			<input type="checkbox"/>	<input type="checkbox"/>
Heart murmurs	<input type="checkbox"/>	<input type="checkbox"/>			<input type="checkbox"/>	<input type="checkbox"/>
Loss of appetite	<input type="checkbox"/>	<input checked="" type="checkbox"/>	5	2003	<input type="checkbox"/>	<input checked="" type="checkbox"/>
Persistent fever	<input type="checkbox"/>	<input type="checkbox"/>			<input type="checkbox"/>	<input type="checkbox"/>
Night sweats	<input type="checkbox"/>	<input type="checkbox"/>			<input type="checkbox"/>	<input type="checkbox"/>
Generalized aching	<input type="checkbox"/>	<input checked="" type="checkbox"/>	5	2003	<input type="checkbox"/>	<input checked="" type="checkbox"/>
Loss of height	<input type="checkbox"/>	<input type="checkbox"/>			<input type="checkbox"/>	<input type="checkbox"/>
Joint pain	<input type="checkbox"/>	<input checked="" type="checkbox"/>	5	2003	<input type="checkbox"/>	<input checked="" type="checkbox"/>
Frequent muscle pain	<input type="checkbox"/>	<input checked="" type="checkbox"/>	5	2003	<input type="checkbox"/>	<input checked="" type="checkbox"/>



**MENTOR****Core Gel Breast  
IDE Clinical Trial****2 YEAR VISIT****PATIENT STUDY ID:**

TRIAL NO

10-009

COUNTRY NO

0

0

1

PATIENT INITIALS

**RHEUMATOLOGY SYMPTOMS (Page 2 of 2)**

Please check any current symptoms which:

1. The patient experiences on a regular basis
2. The cause is unknown and cannot be attributed to any patient activity.

RHEUMATOLOGY SYMPTOM	STATUS SINCE LAST VISIT		DATE OF ONSET (only if new since last visit)		STATUS AS OF THIS VISIT	
	CONTINUING	NEW	month	year	RESOLVED	CONTINUING
Numbness of hands	<input type="checkbox"/>	<input type="checkbox"/>			<input type="checkbox"/>	<input type="checkbox"/>
Jaw pain	<input type="checkbox"/>	<input checked="" type="checkbox"/>	5	2003	<input type="checkbox"/>	<input checked="" type="checkbox"/>
Open sores	<input type="checkbox"/>	<input type="checkbox"/>			<input type="checkbox"/>	<input type="checkbox"/>
Redness of eyes	<input type="checkbox"/>	<input type="checkbox"/>			<input type="checkbox"/>	<input type="checkbox"/>
Dryness of mouth	<input type="checkbox"/>	<input type="checkbox"/>			<input type="checkbox"/>	<input type="checkbox"/>
Back pain/stiffness	<input type="checkbox"/>	<input checked="" type="checkbox"/>	5	2003	<input type="checkbox"/>	<input checked="" type="checkbox"/>
Severe chest pains	<input type="checkbox"/>	<input type="checkbox"/>			<input type="checkbox"/>	<input type="checkbox"/>
Chronic cough	<input type="checkbox"/>	<input type="checkbox"/>			<input type="checkbox"/>	<input type="checkbox"/>
Difficulty swallowing	<input type="checkbox"/>	<input type="checkbox"/>			<input type="checkbox"/>	<input type="checkbox"/>
Frequent, severe or persistent diarrhea or constipation	<input type="checkbox"/>	<input checked="" type="checkbox"/>	5	2003	<input type="checkbox"/>	<input checked="" type="checkbox"/>
Severe rashes	<input type="checkbox"/>	<input type="checkbox"/>			<input type="checkbox"/>	<input type="checkbox"/>
Frequent muscle cramps	<input type="checkbox"/>	<input checked="" type="checkbox"/>	5	2003	<input type="checkbox"/>	<input checked="" type="checkbox"/>
Severe dryness of skin	<input type="checkbox"/>	<input type="checkbox"/>			<input type="checkbox"/>	<input type="checkbox"/>
Tender lumps/bumps	<input type="checkbox"/>	<input type="checkbox"/>			<input type="checkbox"/>	<input type="checkbox"/>
Excessive sensitivity to sun	<input type="checkbox"/>	<input type="checkbox"/>			<input type="checkbox"/>	<input type="checkbox"/>
Color changes on hands or feet with cold exposure	<input type="checkbox"/>	<input type="checkbox"/>			<input type="checkbox"/>	<input type="checkbox"/>
Joint pain	<input type="checkbox"/>	<input checked="" type="checkbox"/>	5	2003	<input type="checkbox"/>	<input checked="" type="checkbox"/>
Frequent hives	<input type="checkbox"/>	<input type="checkbox"/>			<input type="checkbox"/>	<input type="checkbox"/>
Numbness of hands	<input type="checkbox"/>	<input type="checkbox"/>			<input type="checkbox"/>	<input type="checkbox"/>
Tightness of skin	<input type="checkbox"/>	<input type="checkbox"/>			<input type="checkbox"/>	<input type="checkbox"/>
Unusual hair loss	<input type="checkbox"/>	<input type="checkbox"/>			<input type="checkbox"/>	<input type="checkbox"/>
Tenderness of scalp	<input type="checkbox"/>	<input type="checkbox"/>			<input type="checkbox"/>	<input type="checkbox"/>
Severe bruising with little or no injury	<input type="checkbox"/>	<input checked="" type="checkbox"/>	5	2003	<input type="checkbox"/>	<input checked="" type="checkbox"/>

**MENTOR****Core Gel Breast  
IDE Clinical Trial****ADVERSE EVENTS****1 YEAR VISIT****PATIENT STUDY ID:**

TRIAL NO

10-009

COUNTRY NO.

0 0 1

SITE NO

PATIENT NO.

☐ No Adverse Events

Enter one adverse event per line. If the event was experienced at more than one body site, enter each body site on a separate line.

AE CODE* (See Below)	CAUSALITY 1 = Procedure related 2 = Device related 3 = Unknown 4 = Other	EVENT SIDE 0 = N/A 1 = Right 2 = Left	ASSOCIATED BREAST PAIN 0 = None 1 = Mild 2 = Moderate 3 = Severe	ONSET DATE month day year	SEVERITY 1 = Mild 2 = Moderate 3 = Severe	TREATMENT REQUIRED (check all that apply) 1 = No Treatment 2 = Medication (specify) 3 = Secondary Procedure (enter Procedure Type Code and date below, and complete Secondary Procedures Report for all procedures performed for this date)** 4 = Hospitalization (specify # of days and admission date) 5 = Other (specify)	OUTCOME 1 = Resolved 2 = Ongoing 3 = Death 4 = Unknown	RESOLUTION DATE month day yr
3	<input type="checkbox"/> 1 <input checked="" type="checkbox"/> 3 <input type="checkbox"/> 2 <input type="checkbox"/> 4	<input type="checkbox"/> 0 <input checked="" type="checkbox"/> 1 <input type="checkbox"/> 2	<input checked="" type="checkbox"/> 0 <input type="checkbox"/> 3 <input type="checkbox"/> 1 <input type="checkbox"/> 2	7 unk 2002	<input checked="" type="checkbox"/> 1 <input type="checkbox"/> 2 <input type="checkbox"/> 3	<input type="checkbox"/> 1 <input checked="" type="checkbox"/> 2 Accolate <input type="checkbox"/> 3 Procedure Type Code: _____ <input type="checkbox"/> 4 _____ days, Date: ____/____/____ <input checked="" type="checkbox"/> 5 Ultrasound	<input type="checkbox"/> 1 <input type="checkbox"/> 4 <input checked="" type="checkbox"/> 2 <input type="checkbox"/> 3	
3	<input type="checkbox"/> 1 <input checked="" type="checkbox"/> 3 <input type="checkbox"/> 2 <input type="checkbox"/> 4	<input type="checkbox"/> 0 <input checked="" type="checkbox"/> 1 <input checked="" type="checkbox"/> 2	<input checked="" type="checkbox"/> 0 <input type="checkbox"/> 3 <input type="checkbox"/> 1 <input type="checkbox"/> 2	7 unk 2002	<input checked="" type="checkbox"/> 1 <input type="checkbox"/> 2 <input type="checkbox"/> 3	<input type="checkbox"/> 1 <input checked="" type="checkbox"/> 2 Accolate <input type="checkbox"/> 3 Procedure Type Code: _____ <input type="checkbox"/> 4 _____ days, Date: ____/____/____ <input checked="" type="checkbox"/> 5 Ultrasound	<input type="checkbox"/> 1 <input type="checkbox"/> 4 <input checked="" type="checkbox"/> 2 <input type="checkbox"/> 3	

**\*\*Complete Secondary Procedures Report. If new study device is implanted, complete Re-Implantation Report.**

Investigator's Signature

11 06 2002  
month day year**\*ADVERSE EVENT CODES**

- 1 = Asymmetry
- 2 = Baker II Capsular Contracture with Surgical Intervention
- 3 = Baker III Capsular Contracture
- 4 = Baker IV Capsular Contracture
- 5 = Breast pain not associated with any other complication
- 6 = Breast—Unacceptably Low Sensitivity
- 7 = Breast—Unacceptably High Sensitivity
- 8 = Calcification
- 9 = Delayed Wound Healing
- 10 = Extrusion
- 11 = Granuloma
- 12 = Hematoma
- 13 = Hypertrophic Scarring
- 14 = Infection

- 15 = Lymphadenopathy
- 16 = Necrosis
- 17 = New Diagnosis of Breast Cancer
- 18 = New Diagnosis of Rheumatic Disease, specify: \_\_\_\_\_
- 19 = Nipple—Unacceptably Low Sensitivity
- 20 = Nipple—Unacceptably High Sensitivity
- 21 = Position Change
- 22 = Ptosis
- 23 = Rupture
- 24 = Seroma
- 25 = Size Change—Patient Request
- 26 = Size Change—Physician Assessment only
- 27 = Wrinkling

**†SECONDARY PROCEDURE TYPE CODES**

- 81 = Biopsy
- 82 = Capsulectomy
- 83 = Explanation with Replacement\*\*
- 84 = Explanation without Replacement
- 85 = Incision and Drainage
- 86 = Mastopexy
- 87 = Open Capsulotomy
- 88 = Position Change
- 89 = Scar Revision
- 90 = Skin Adjustment
- 91 = Other, specify: \_\_\_\_\_
- 92 = Other, specify: \_\_\_\_\_

WHITE ORIGINAL. MENTOR AFFILIATE  
8/15/00

YELLOW MENTOR

PINK INVESTIGATOR SITE

	<b>Core Gel Breast IDE Clinical Trial</b>	<b>ADVERSE EVENTS</b>				<b>2 YEAR VISIT</b>
	TRIAL NO. <b>PATIENT STUDY ID:</b> 10-009	COUNTRY NO. 0 0 1	SITE NO.	PATIENT NO.	PATIENT INITIALS <div style="background-color: black; width: 100px; height: 20px;"></div>	<input type="checkbox"/> No Adverse Events

Enter one adverse event per line. If the event was experienced at more than one body site, enter each body site on a separate line.

AE CODE* (See Below)	CAUSALITY 1 = Procedure related 2 = Device related 3 = Unknown 4 = Other	EVENT SIDE 0 = N/A 1 = Right 2 = Left	ASSOCIATED BREAST PAIN 0 = None 1 = Mild 2 = Moderate 3 = Severe	ONSET DATE			SEVERITY 1 = Mild 2 = Moderate 3 = Severe	TREATMENT REQUIRED (check all that apply)		OUTCOME 1 = Resolved 2 = Ongoing 3 = Death 4 = Unknown	RESOLUTION DATE		
				month	day	year		1 = No Treatment 2 = Medication (specify) 3 = Secondary Procedure (enter Procedure Type Code and date below, and complete Secondary Procedures Report for all procedures performed for this date)** 4 = Hospitalization (specify # of days and admission date) 5 = Other (specify)	4 ___ days, Date: ___/___/___		month	day	year
18	<input type="checkbox"/> 1 <input checked="" type="checkbox"/> 3 <input checked="" type="checkbox"/> 0 <input type="checkbox"/> 2 <input type="checkbox"/> 4 <input type="checkbox"/> 1	<input checked="" type="checkbox"/> 0 <input type="checkbox"/> 1 <input type="checkbox"/> 2	<input checked="" type="checkbox"/> 0 <input type="checkbox"/> 3 <input type="checkbox"/> 1 <input type="checkbox"/> 2	5    unk    2003	<input type="checkbox"/> 1 <input type="checkbox"/> 2 <input checked="" type="checkbox"/> 3	<input type="checkbox"/> 1 <input type="checkbox"/> 2 <input type="checkbox"/> 3 Procedure Type Code: ___	<input type="checkbox"/> 4 ___ days, Date: ___/___/___ <input checked="" type="checkbox"/> 5 Rheumatoid Workup Procedure Date: ___/___/___	<input type="checkbox"/> 1 <input type="checkbox"/> 4 <input checked="" type="checkbox"/> 2 <input type="checkbox"/> 3	month    day    year	<input type="checkbox"/> 1 <input type="checkbox"/> 4 <input type="checkbox"/> 2 <input type="checkbox"/> 3	month    day    year		
19	<input type="checkbox"/> 1 <input type="checkbox"/> 3 <input type="checkbox"/> 2 <input type="checkbox"/> 4	<input type="checkbox"/> 0 <input type="checkbox"/> 1 <input type="checkbox"/> 2	<input type="checkbox"/> 0 <input type="checkbox"/> 3 <input type="checkbox"/> 1 <input type="checkbox"/> 2	month    day    year	<input type="checkbox"/> 1 <input type="checkbox"/> 2 <input type="checkbox"/> 3	<input type="checkbox"/> 1 <input type="checkbox"/> 2 <input type="checkbox"/> 3 Procedure Type Code: ___	<input type="checkbox"/> 4 ___ days, Date: ___/___/___ <input type="checkbox"/> 5 Procedure Date: ___/___/___	<input type="checkbox"/> 1 <input type="checkbox"/> 4 <input type="checkbox"/> 2 <input type="checkbox"/> 3	month    day    year	<input type="checkbox"/> 1 <input type="checkbox"/> 4 <input type="checkbox"/> 2 <input type="checkbox"/> 3	month    day    year		

Investigator's Signature: \_\_\_\_\_

7 99 2003  
month    day    year

**\*Complete Secondary Procedures Report. If new study device is implanted, complete Re-implantation Report.**

<p style="text-align: center;"><b>*ADVERSE EVENT CODES</b></p> <div style="display: flex;"> <div style="flex: 1;">           1 = Asymmetry            2 = Baker II Capsular Contracture with Surgical Intervention            3 = Baker III Capsular Contracture            4 = Baker IV Capsular Contracture            5 = Breast pain not associated with any other complication            6 = Breast—Unacceptably Low Sensitivity            7 = Breast—Unacceptably High Sensitivity            8 = Calcification            9 = Delayed Wound Healing            10 = Extrusion            11 = Granuloma            12 = Hematoma            13 = Hypertrophic Scarring            14 = Infection         </div> <div style="flex: 1;">           15 = Lymphadenopathy            16 = Necrosis            17 = New Diagnosis of Breast Cancer            18 = New Diagnosis of Rheumatic Disease, specify: <u>Seronegative Rheumatoid Arthritis</u>            19 = Nipple—Unacceptably Low Sensitivity            20 = Nipple—Unacceptably High Sensitivity            21 = Position Change            22 = Ptosis            23 = Rupture            24 = Seroma            25 = Size Change—Patient Request            26 = Size Change—Physician Assessment only            27 = Wrinkling         </div> <div style="flex: 1;">           28 = Lactation Difficulties, specify: _____            29 = Other, specify: _____            30 = Other, specify: _____         </div> </div>	<p style="text-align: center;"><b>†SECONDARY PROCEDURE TYPE CODES</b></p> 81 = Biopsy 82 = Capsulectomy 83 = Explantation with Replacement** 84 = Explantation without Replacement 85 = Incision and Drainage 86 = Mastopexy 87 = Open Capsulotomy 88 = Position Change 89 = Scar Revision 90 = Skin Adjustment 91 = Other, specify: _____ 92 = Other, specify: _____
---	--

## New Diagnosis of Connective Tissue Disease Patient Summaries

**Study ID:****Cohort:** Augmentation**DOS:** 10/23/00**Implant Type:** smooth round gel**Placement:** subpectoral**MRI Substudy:** NO**MRI Scan Dates:** n/a**Investigator:**

This patient was enrolled in the Core Gel Study on 10/23/00 in the Augmentation cohort. No rheumatology symptoms were documented at the baseline and 1 Year visits. At the 2 Year visit, the patient reported the following symptoms: fatigue, insomnia, weakness, exhaustion, joint swelling, heel pain, frequent cramps, numbness of feet, night sweats, generalized aching joint pain, frequent muscle pain, numbness of hands, chronic cough, joint swelling, joint tenderness and swollen digits. She was referred to a rheumatologist,

ordered the following tests:

1SH <0.004

T3 uptake 37

Free thyroxine 3.6

He reports these values are in the low-normal level. Her thyroid is in the upper limits of normal. She began taking levothyroid 0.025 mg. He notes she has fibromyalgia syndrome and myofascial pain syndrome as a result of her thyroid deficiency. This consult was reviewed by a rheumatology expert who said she has hypothyroidism and as a result has thyroiditis, which is autoimmune in origin. The diagnosis should be reported as "Other:thyroiditis". This diagnosis was made 32 months from time of surgery.

At the 3 Year visit, all her symptoms had resolved with the exception of the following: loss of weight without dieting, joint swelling and tenderness.

This patient did not undergo an MRI scan. No rupture was suspected. She continues in the Core Gel Study under the care of [redacted]. will return for her 4 Year follow-up visit in 2004

7/12  
copy to Corzfel notebook

Board Certified - Rheumatic Diseases

Washington, D. C. 20037

RHEUMATOLOGY VISIT

enrolled in  
CORE 10/83/00

October 21, 2002

Re: [REDACTED]

[REDACTED] continues to have arthralgias and myalgias but she is no longer getting arthritic inflammatory swelling. Her lab tests are completely negative for autoimmune arthritis and a bone scan done on October 4, 2002 was completely normal. The patient continues to have fatigue, myalgias, hair loss, a feeling of generalized coldness, and an inability to recover from her relatively aggressive exercise program which she has slowed down on. The patient does have a family history of thyroid disease in at least two relatives.

PHYSICAL EXAMINATION: Pulse 75, B/P 100/70, Weight 190-1/2 pounds. The patient has nonspecific soft tissue pain in the mid-thoracic and lower lumbar region without evidence of radicular pain and negative straight leg raising. What is interesting on her examination is that all her deep tendon reflexes are slowed, being only 1+ to trace positive with slow recovery time. Plantar reflex is negative. No sensory or motor deficit. No peripheral joint arthritis.

IMPRESSION:

1. Arthralgias.
2. Myalgias.
3. Fatigue.

The patient has had two thyroid tests in the low-normal level. She could certainly have an autoimmune thyroid problem. Thyroid antibody tests were ordered. Her thyroid is upper limits of normal and mildly normal. The patient was also empirically started on Synthroid 0.025 mg to be gradually increased over a month and we will reevaluate at that time.

RRR:

cc:

Thyroid antibodies negative

Chronic Wound - Traumatic Diseases

January 28, 2003

Re: [REDACTED]

Dear Roger

I am pleased to report that [REDACTED] has apparently had a complete resolution of her musculoskeletal pain syndrome on Synthroid 0.15 mg daily.\* While her thyroid deficiency did not appear to be severe and currently is being evaluated by her endocrinologist, the patient also has fibromyalgia syndrome and myofascial pain syndrome, as a consequence of the apparent thyroid deficiency and I have seen other patients who get exaggerated responses in their fibromyalgia when they have a relatively minor thyroid deficiency. The patient is seeing [REDACTED] ter this week to further assess her endocrine status but the patient tells me [REDACTED] else has come up medically. The patient is still challenged with her weight gain and currently, she is at 190 pounds but she has essentially a normal medical examination today and she is encouraged that she begin an exercise program and a weight reduction program. I have advised her not to consider any plastic surgery until she has lost some of the weight that she has gained. We will check her thyroid levels on her current dose of medication.

Sincerely,

*[Handwritten signature]*

RRR:mdj:mpg  
cc:

\* TSH is low - patient had raised her synthroid from 0.075 to 0.15 - will reduce synthroid to 0.125 & recheck thyroid level

ERROR: limitcheck  
OFFENDING COMMAND:

]

( ( j æ n \$. G l G>{ , °b ª | 15 %.Æ z ~

STACK:

/JBIG2Globals

-mark-

-filestream-

-filestream-

-mark-

/ Filters

[0.0 1.0 ]

/Decode

1

/BitsPerComponent

[2432.0 0.0 0.0 -3200.0 0.0 3200.0 ]

/ImageMatrix

3200

/Height

2432

/Width

1

/ImageType

-mark-

-savelevel-